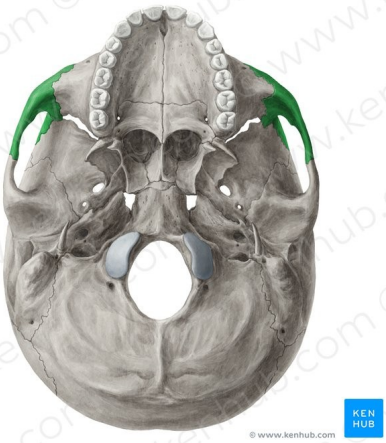

Hueso cigomático

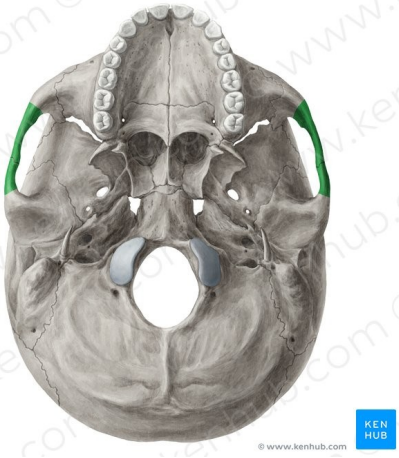

Arco cigomatico

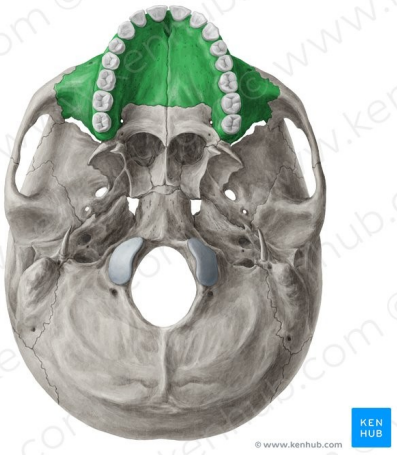

Hueso maxilar

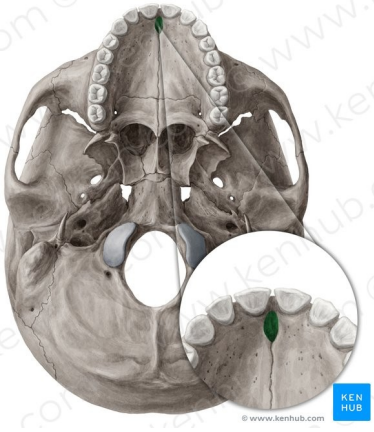

Foramen incisivo del hueso maxilar.

Proceso cigomático del maxilar

Proceso palatino del hueso maxilar

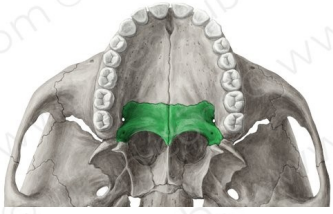

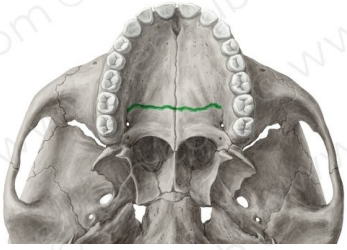

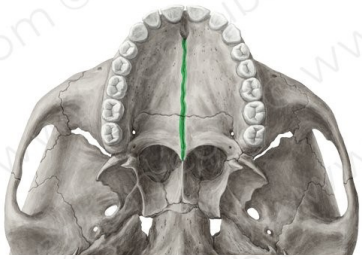

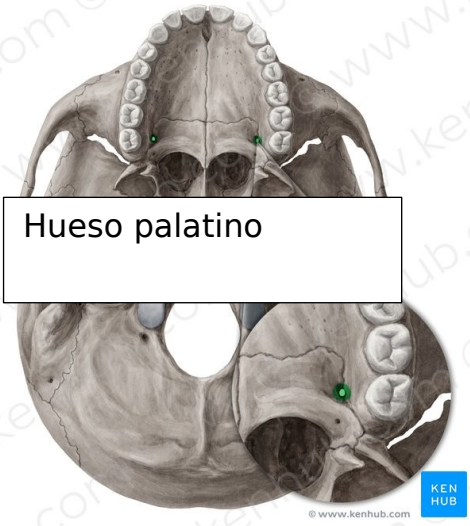

Hueso palatino

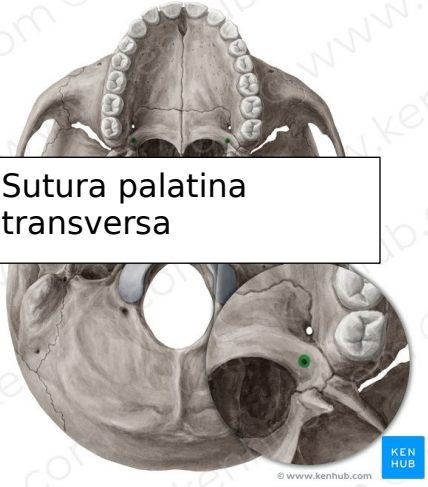

Sutura palatina transversa

Sutura palatina media

Foramen palatino mayor

Foramen palatino menor

coana

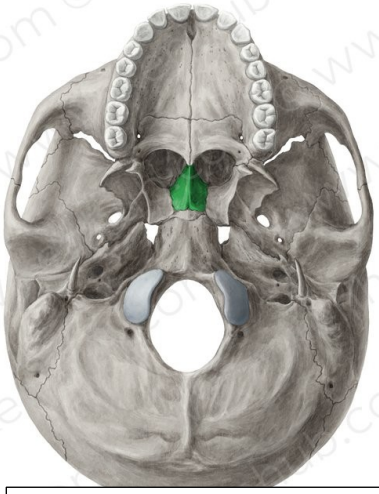

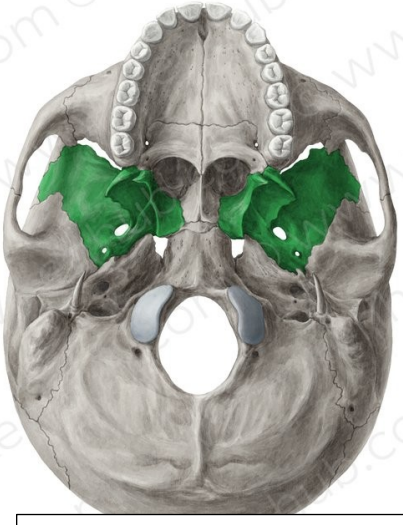

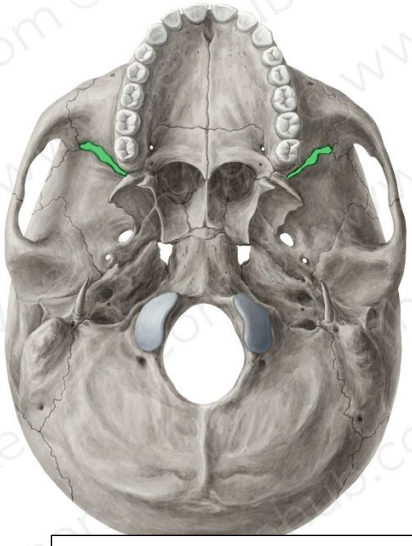

Vómer

Hueso Esfenoides

Fisura orbitaria inferior

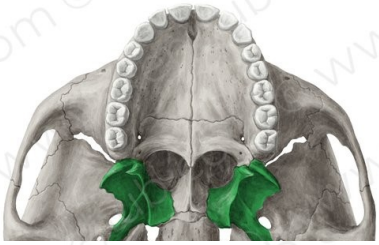

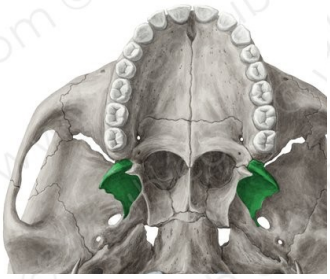

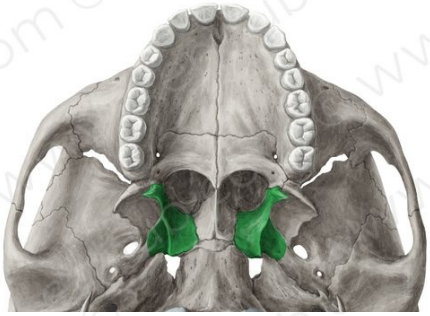

Proceso pterigoides del hueso esfenoides

Lamina lateral del proceso pterigoides del hueso esfenoides

Lamina medial del proceso pterigoides del hueso esfenoides

© www.kenhub.com

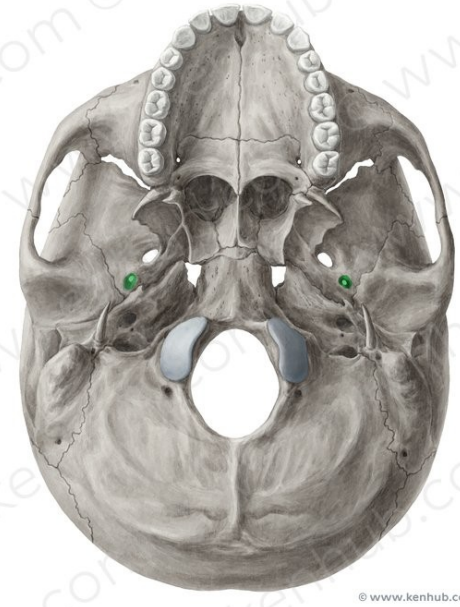

Foramen espinoso del hueso esfenoides

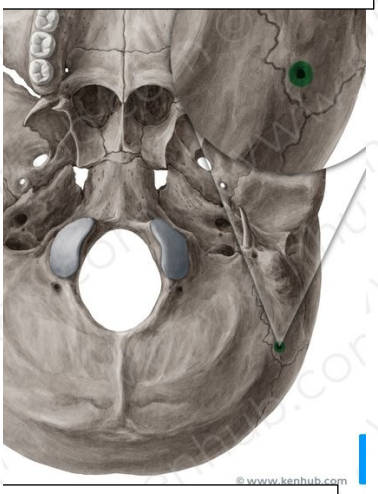

Foramen mastoideo del hueso temporal

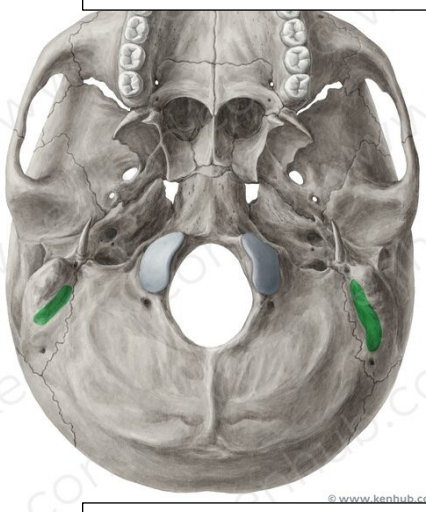

Incisura mastoidea del hueso temporal

Hueso occipital

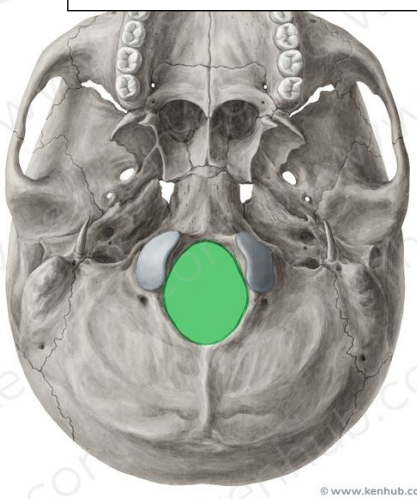

Foramen magno del hueso occipital

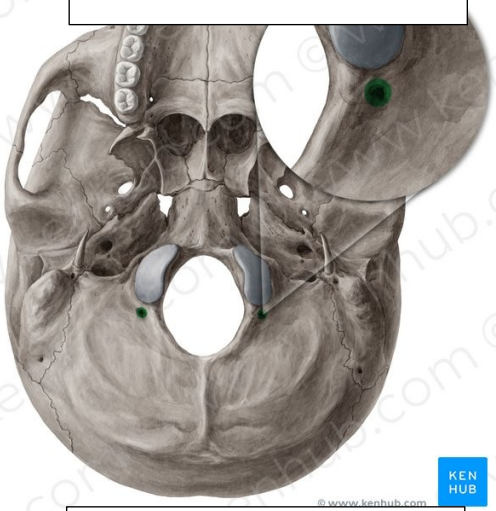

Conducto condileo del hueso occipital

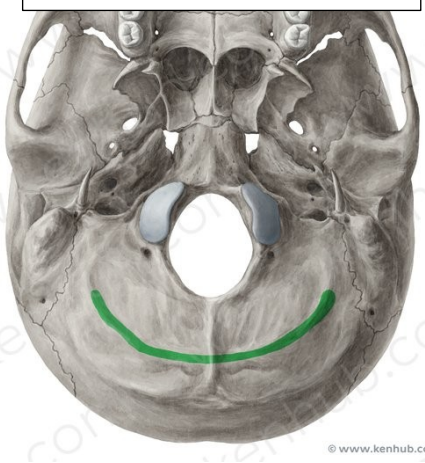

Línea nucal inferior del hueso occipital

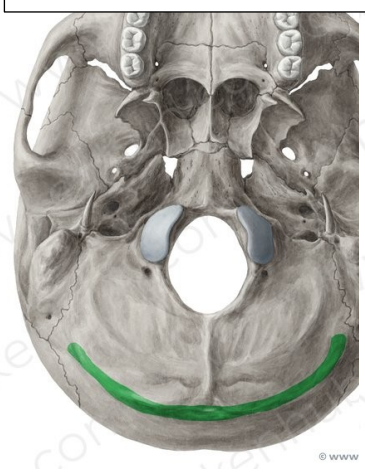

Línea nucal superior del hueso occipital

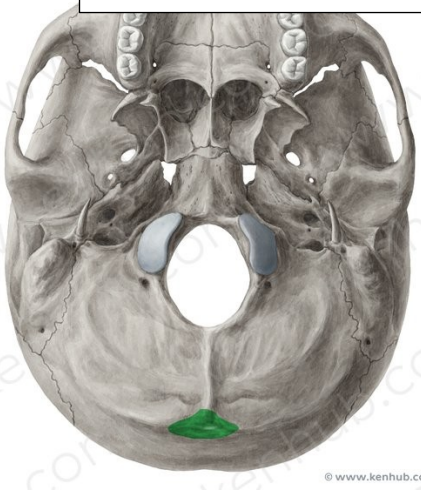

Protuberancia occipital externa

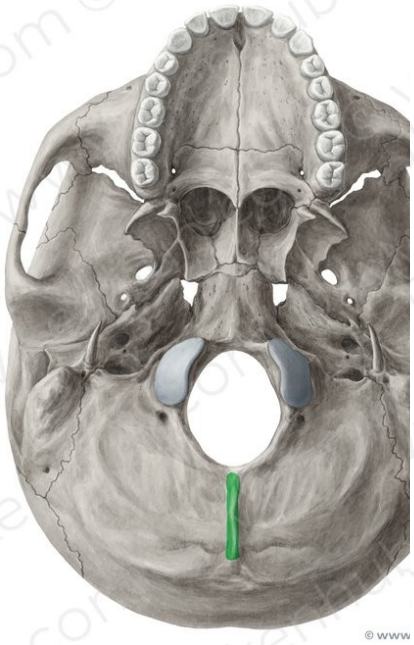

Cresta occipital externa

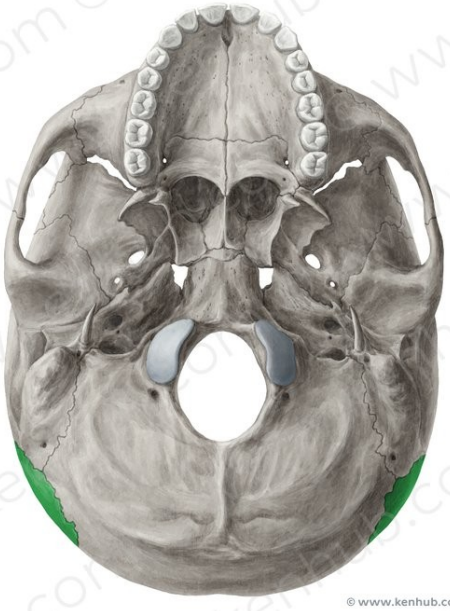

Hueso parietal

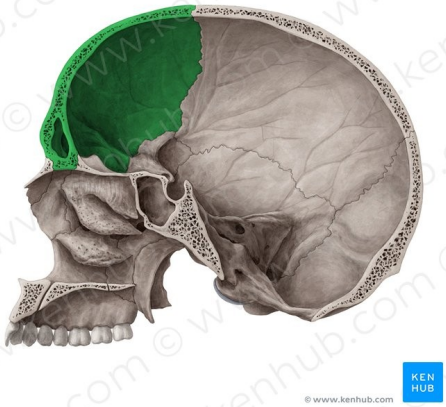

Hueso frontal

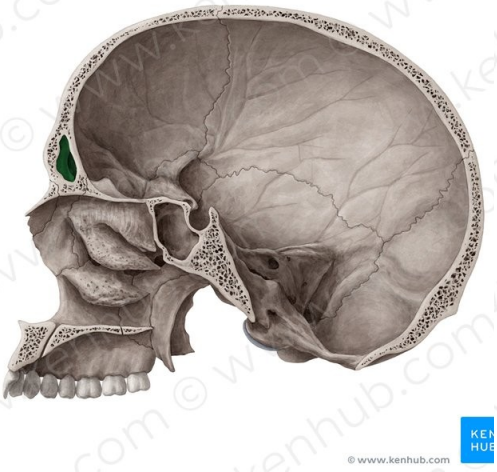

Seno frontal

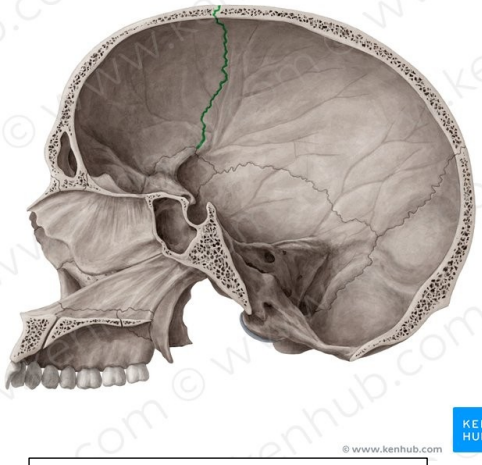

Sutura coronal

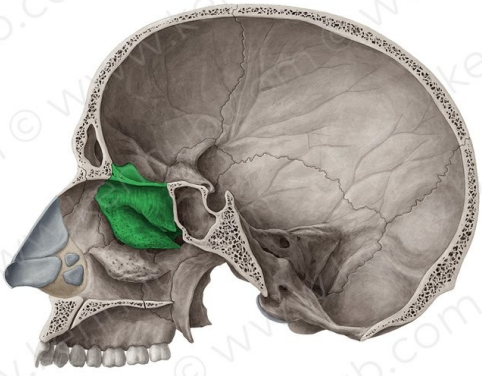

Hueso etmoides

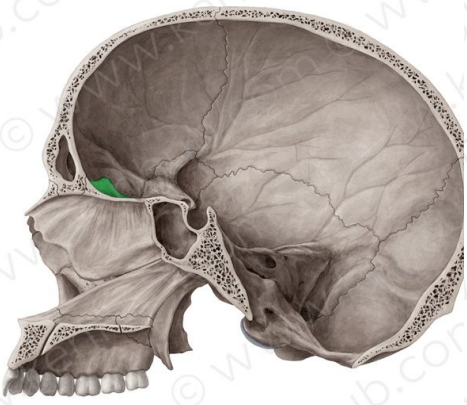

Crista galli del hueso etmoides

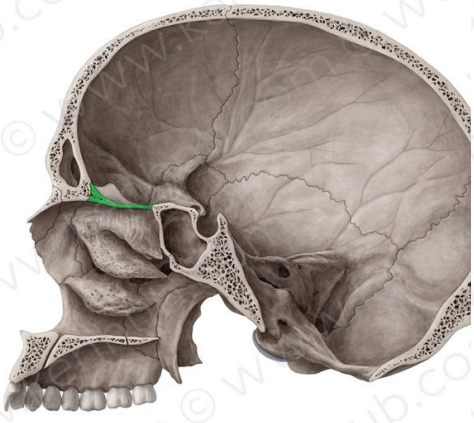

Lamina cribosa del hueso etmoides

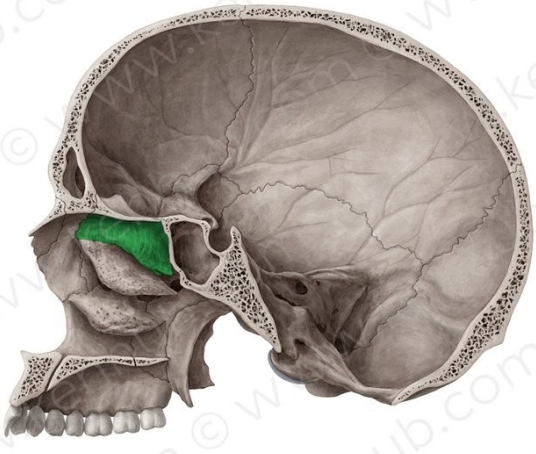

Cornete nasal superior del hueso

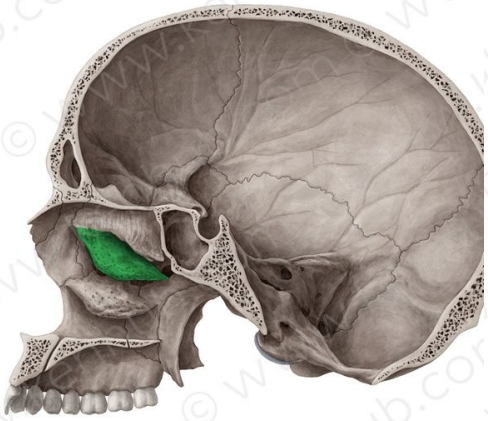

Cornete nasal medio del hueso etmoides

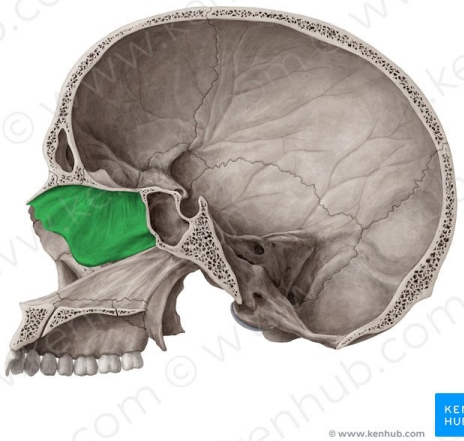

Lamina perpendicular del hueso etmoides

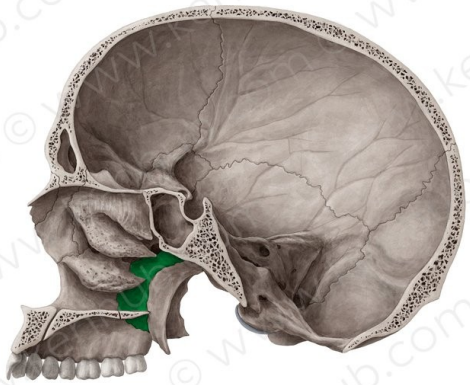

Lamina perpendicular del hueso palatino

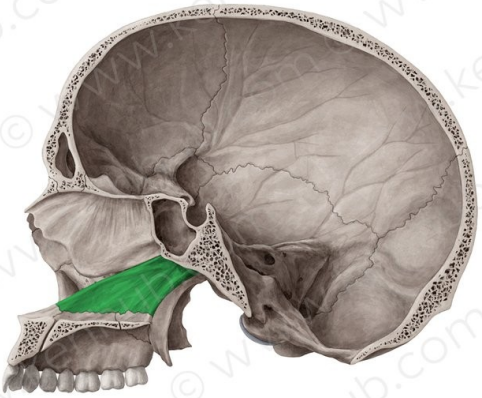

vómer

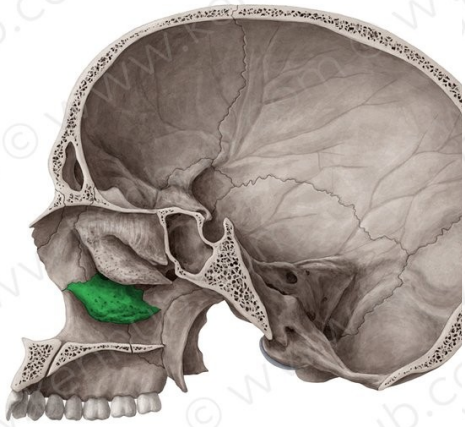

Cornete nasal inferior

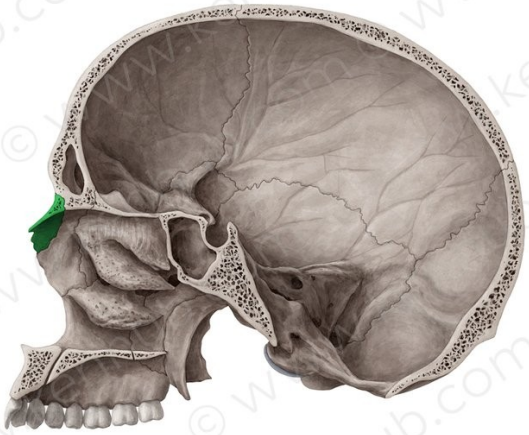

Hueso nasal

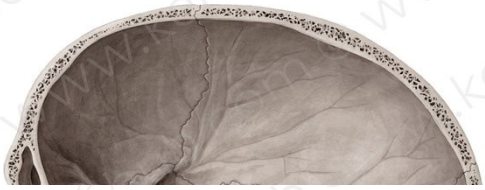

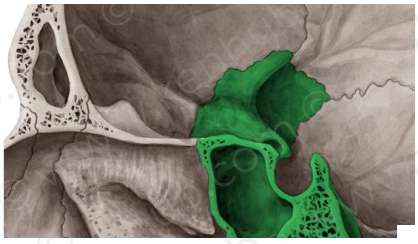

Hueso lagrimal

Hueso esfenoides

Ala mayor del hueso esfenoides

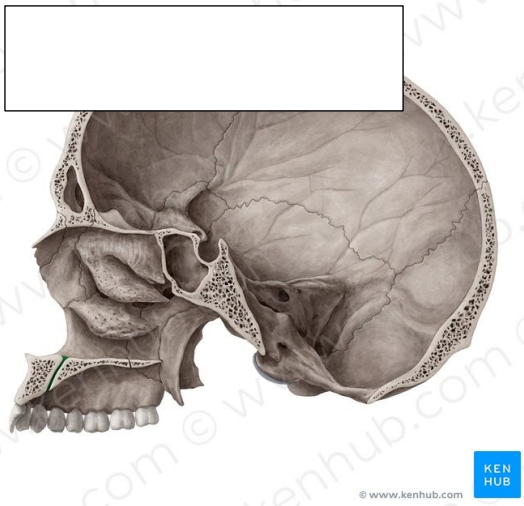

Conducto o fosa incisivo del hueso

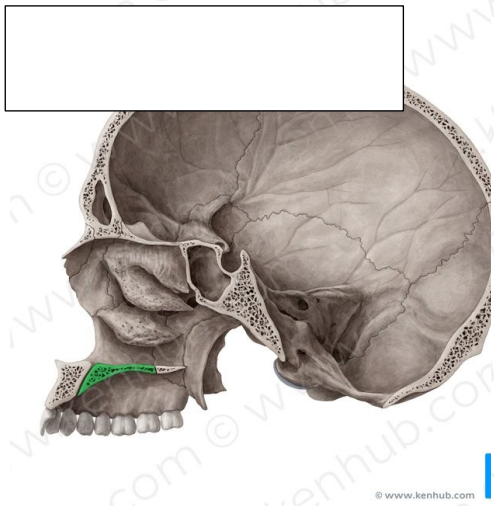

Proceso palatino del hueso maxilar

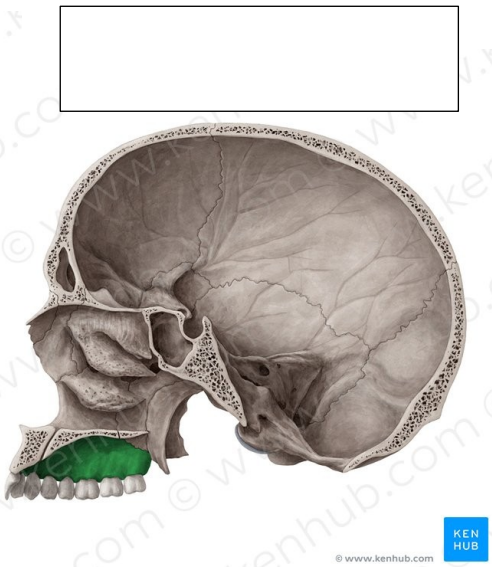

Proceso alveolar del maxilar

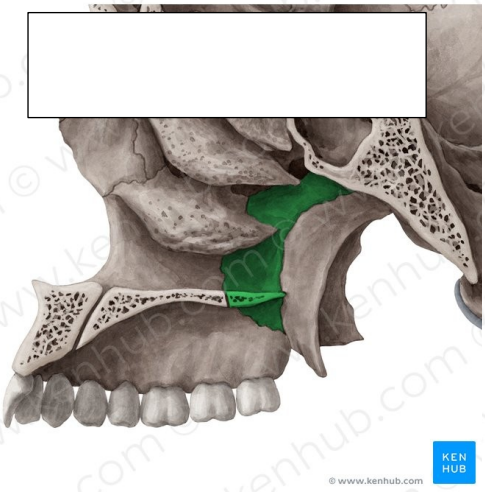

Hueso palatino

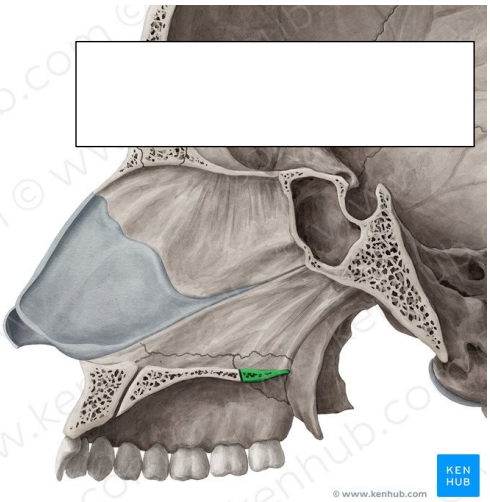

Lamina horizontal del hueso palatino

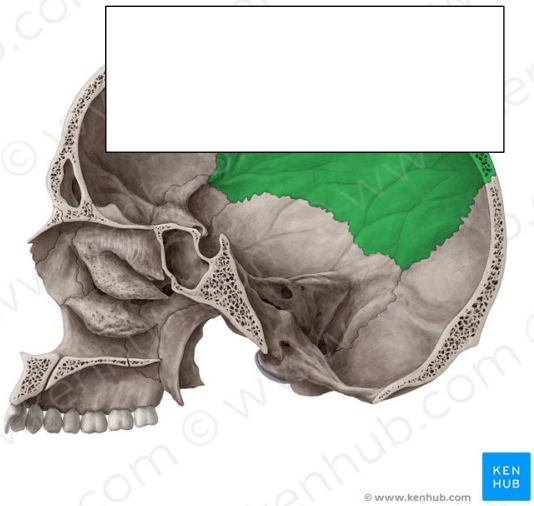

Hueso parietal

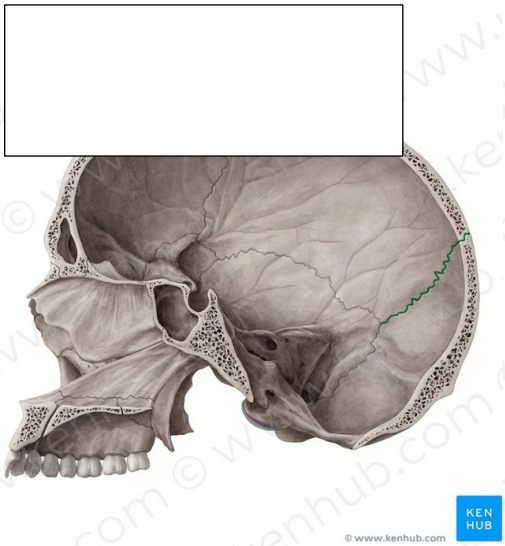

Sutura lambdoidea

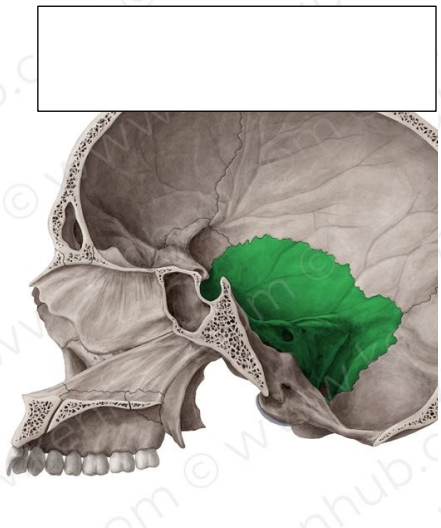

Hueso temporal

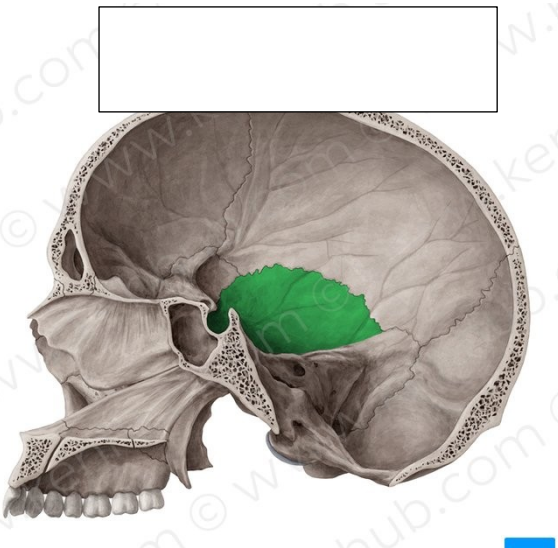

Porción escamosa del hueso temporal

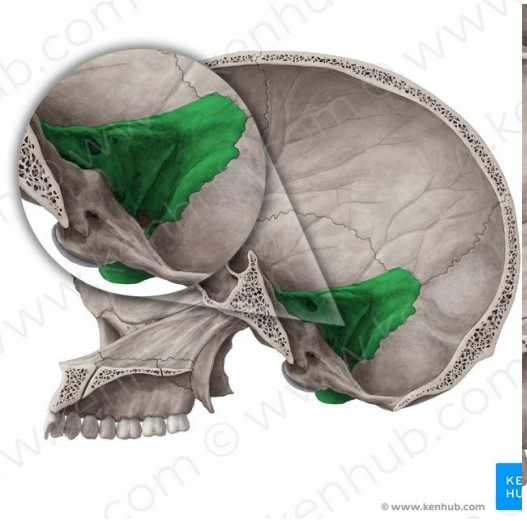

Proceso petrosa del hueso temporal

Conducto auditivo interno

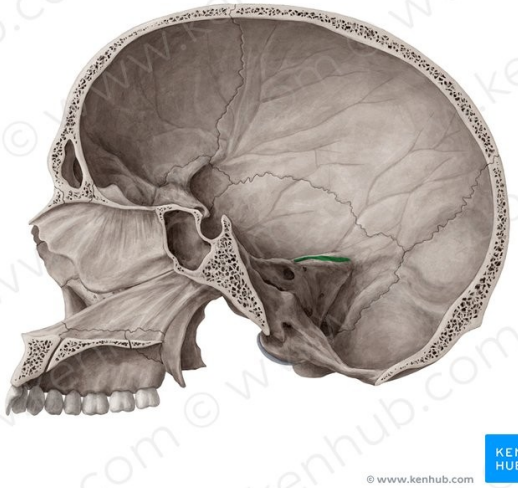

Surco del sino petroso superior

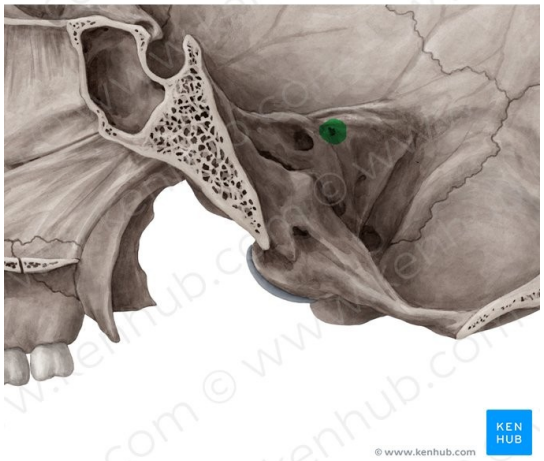

Orificio externo del acueducto vestibular

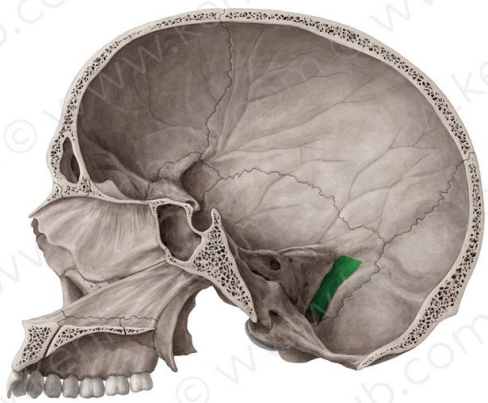

Surco del seno sigmoideo

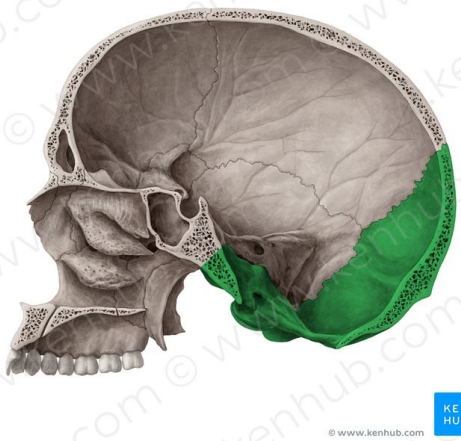

Hueso occipital

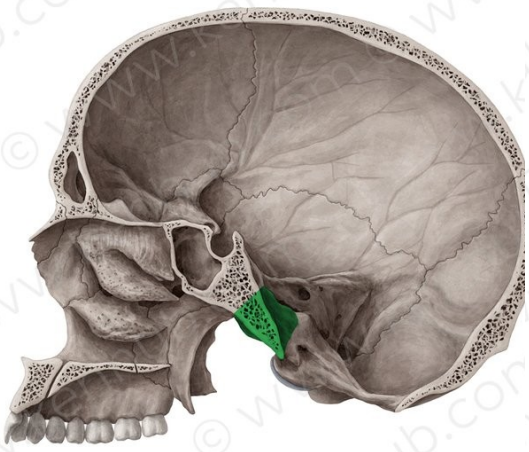

Porción basilar del hueso occipital

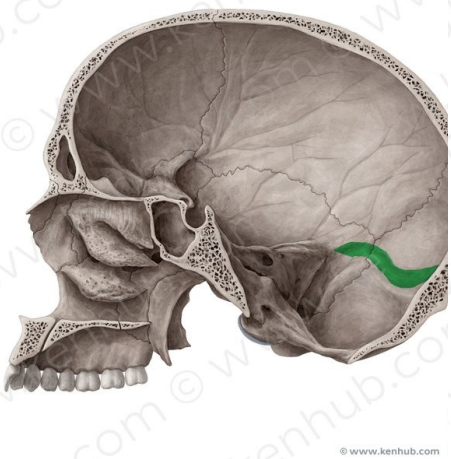

Surco del seno transverso

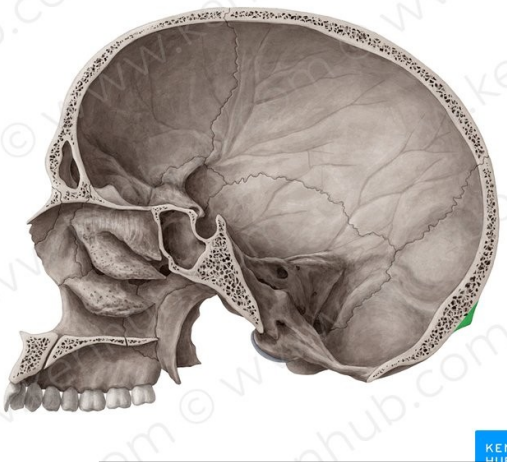

Protuberancia occipital externa

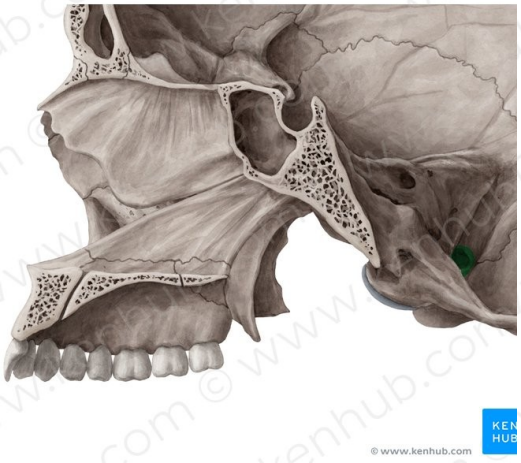

Foramen yugular

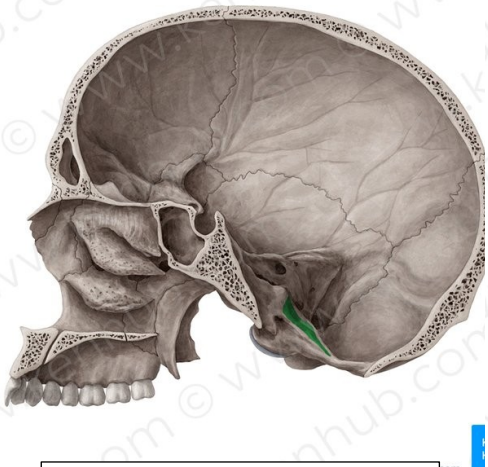

Surco del seno petroso inferior

Conducto del hipogloso del hueso

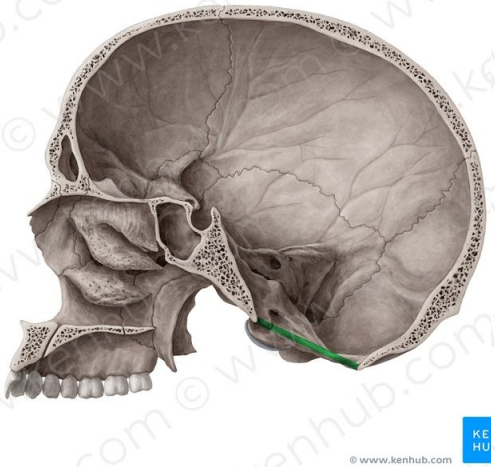

Foramen magno del hueso occipital

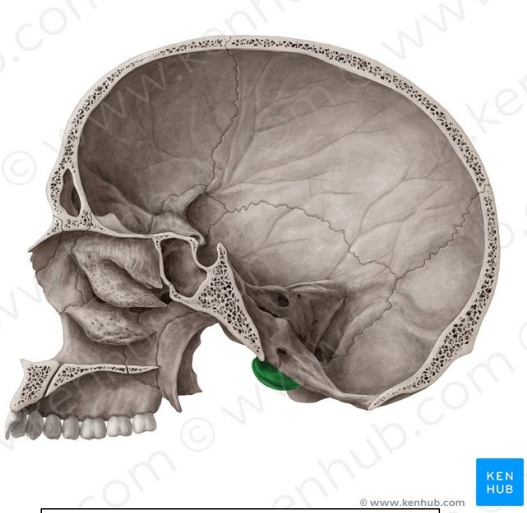

Condilo occipital

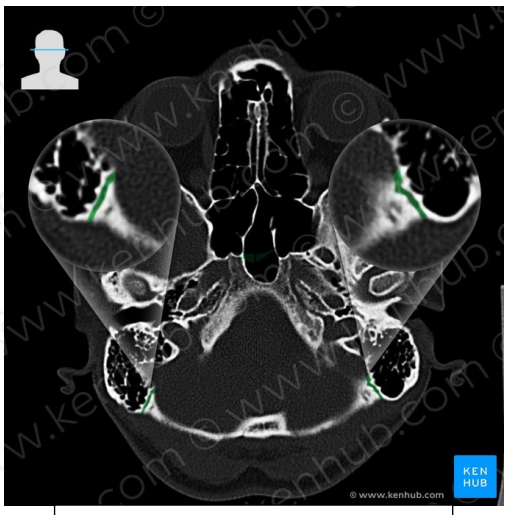

Sutura occipitomastoidea

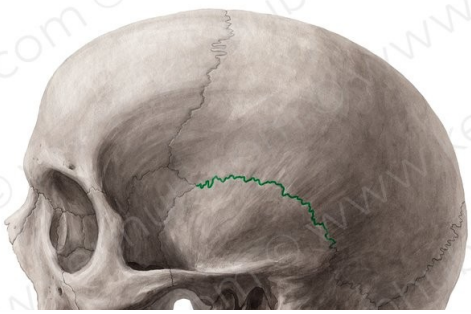

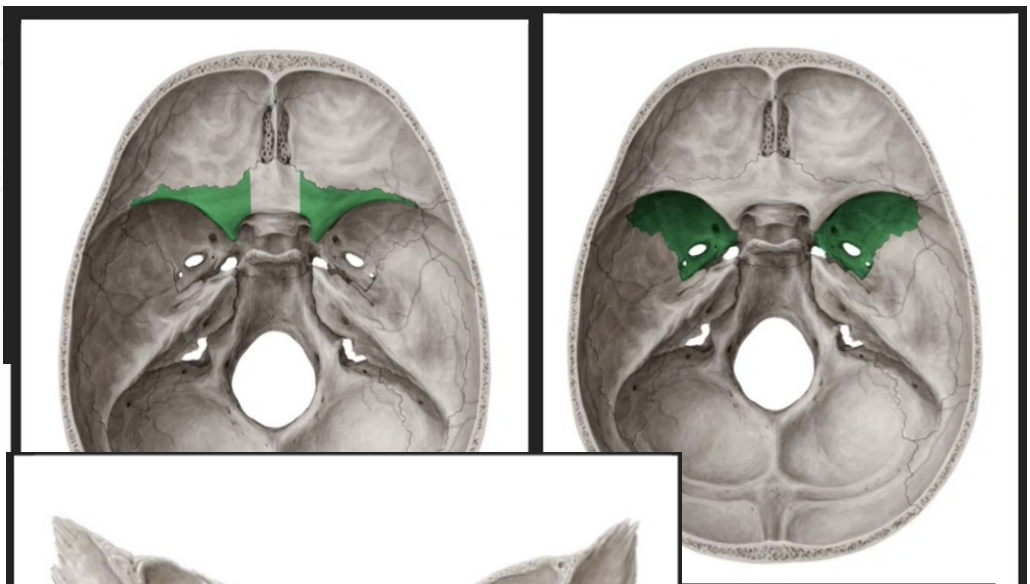

Sutura escamosa

Alas menor del hueso esfenoides

Alas mayores del hueso esfenoides

El cuerpo esfenoide

Conducto aditivo externo

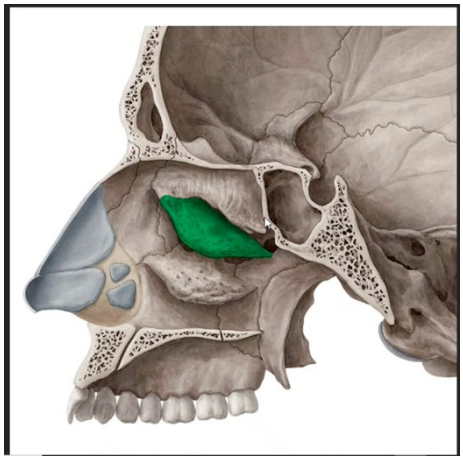

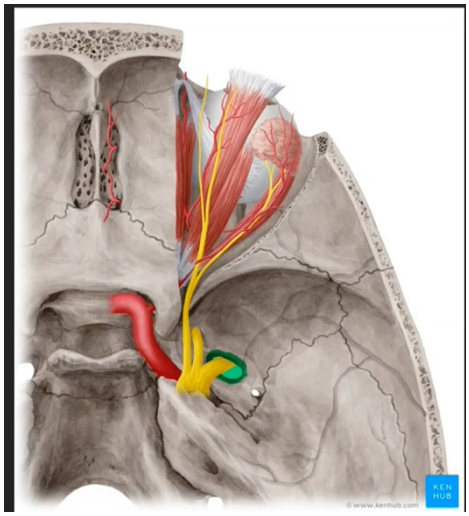

Cornete nasal inferior

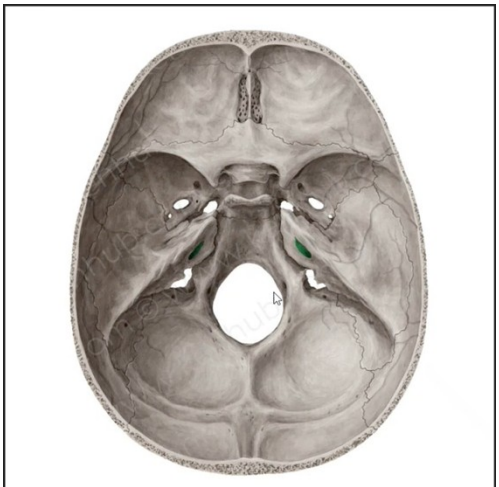

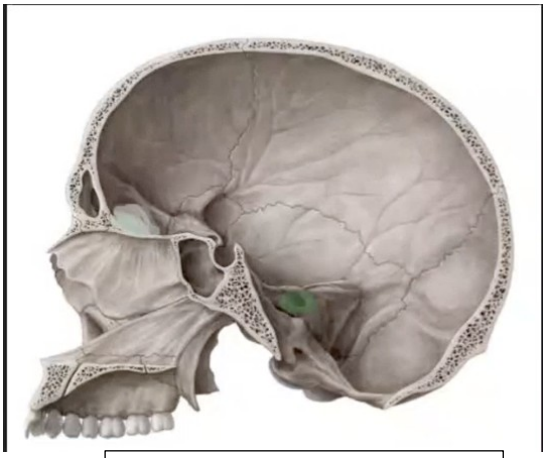

Conducto auditivo interno

El ala menor del esfenoides

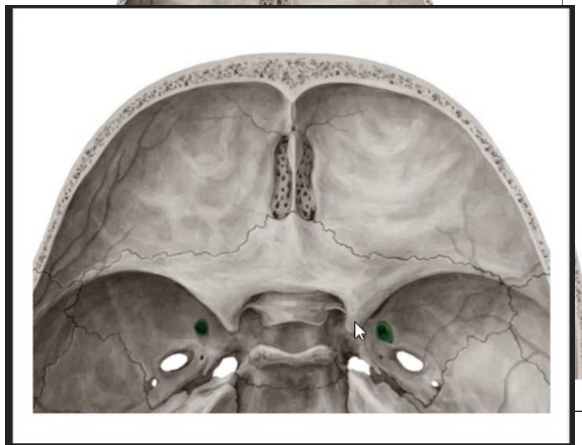

Conducto auditivo interno

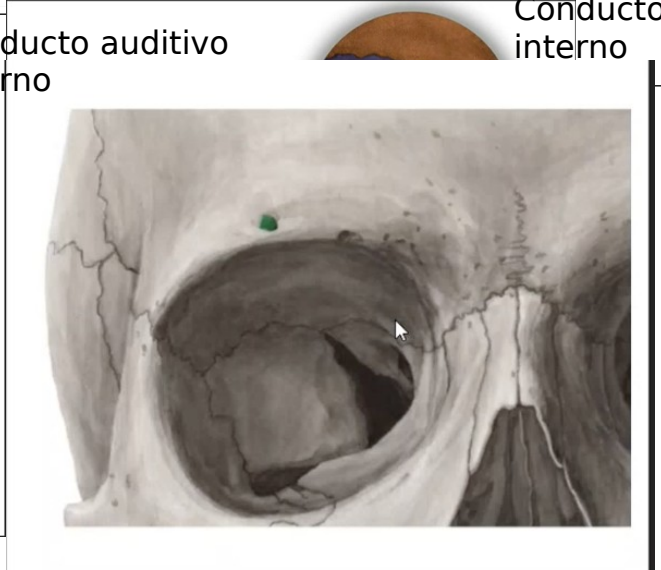

Agujero supraorbitario

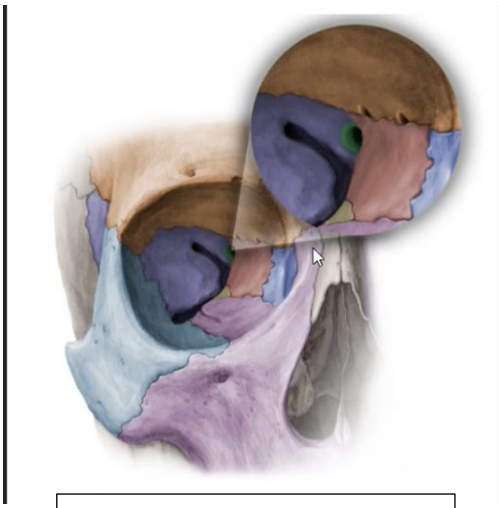

Conducto óptico

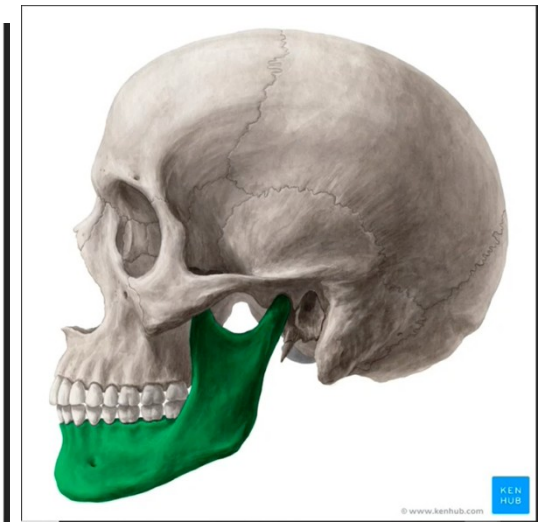

Mandíbula

Mandíbula

Cuerpo de la

Protuberancia mentoniana de la

Tubérculo mentoniano de la mandíbula

Foramen mentoniano de la mandíbula

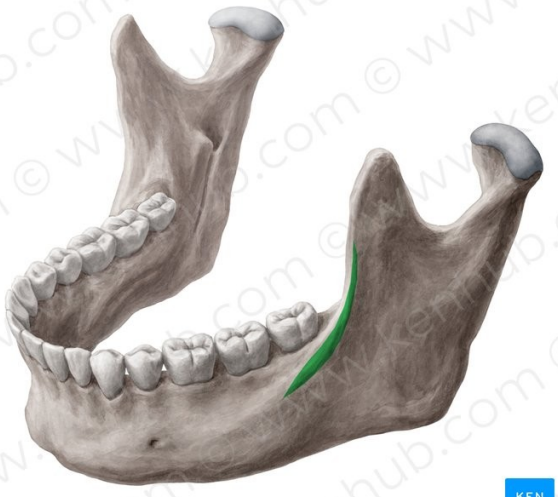

Línea oblicua de la mandíbula

Fosita sublingual de la mandíbula

Línea milohioidea de la mandíbula

Fosita submandibular de la mandíbula

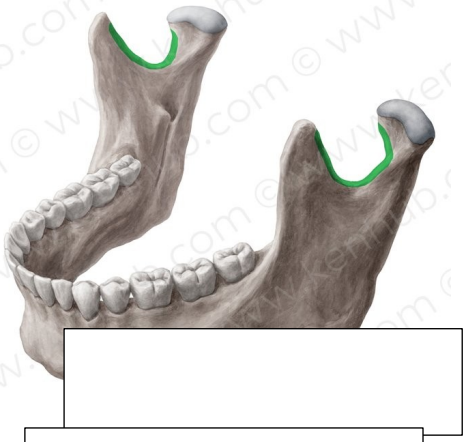

Incisura mandibular

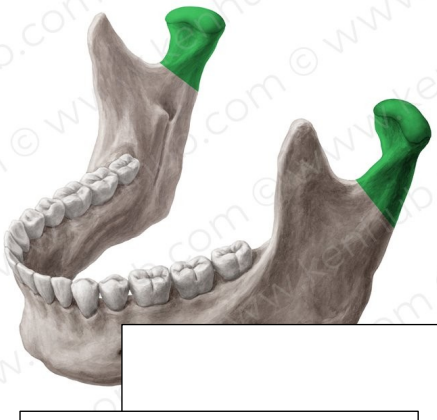

Proceso condilar de la mandíbula

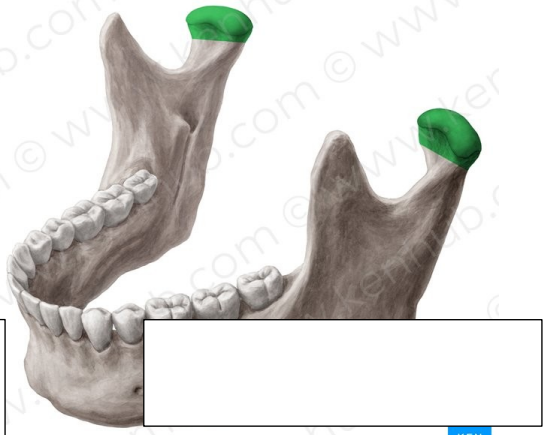

Cabeza de la

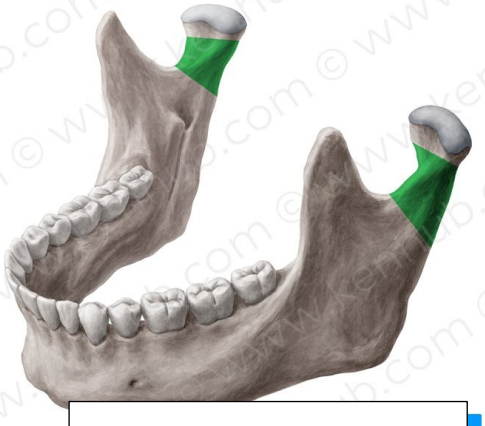

Cuello de la

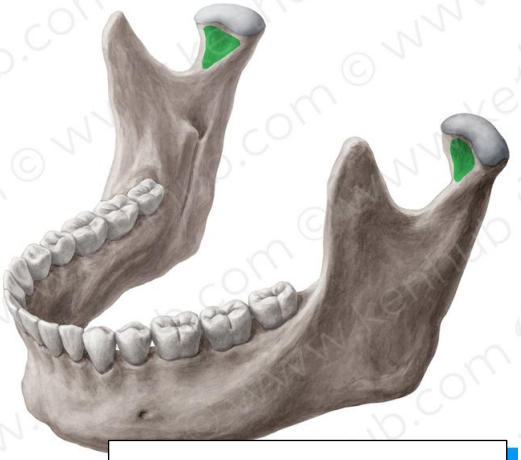

Fosita pterigoidea de la mandibula

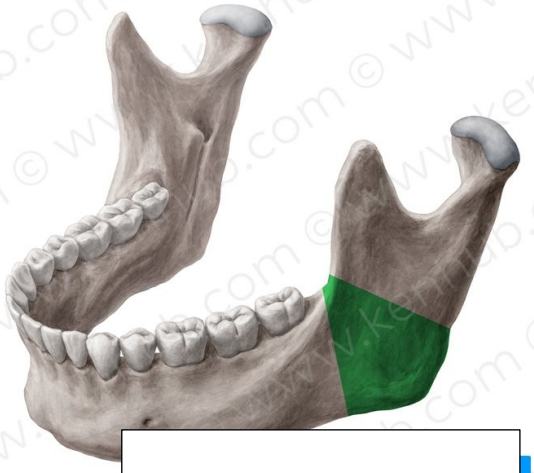

Angulo de la

Tuberosidad maseterina de la

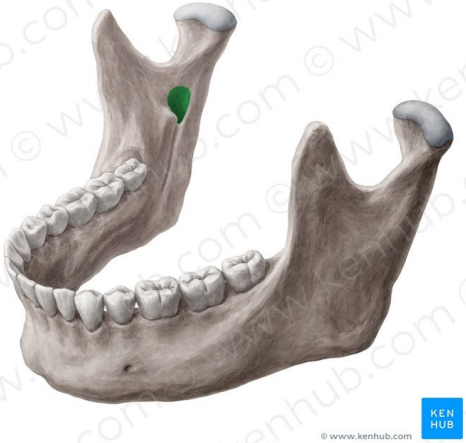

Foramen mandibular

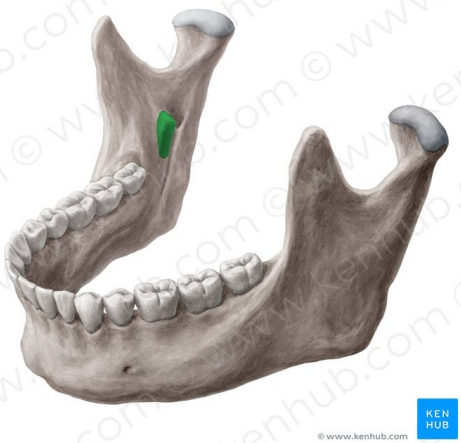

Língula de la

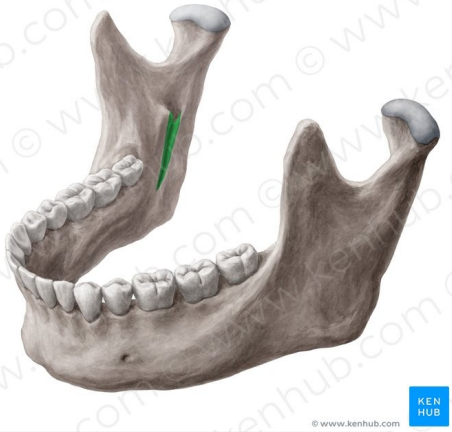

Surco milohioideo

Tuberosidad pterigoidea de la

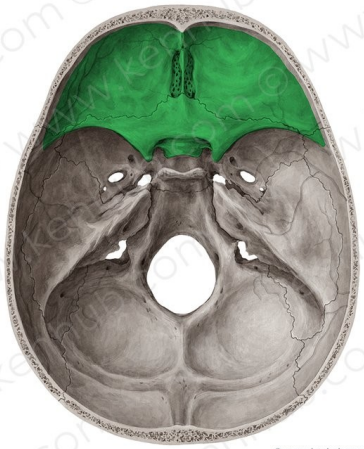

Fosa craneal anterior

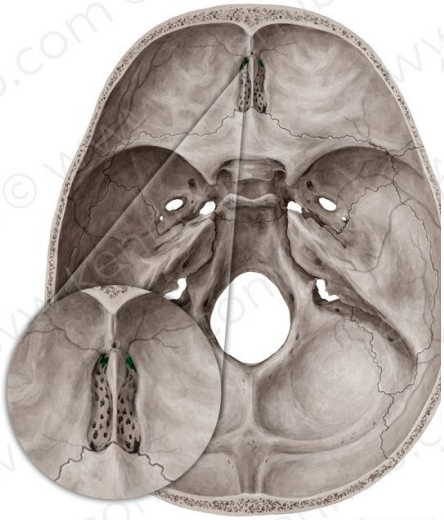

Foramen etmoidal

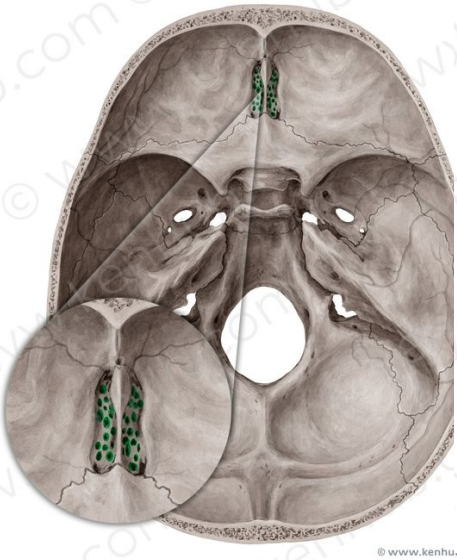

Foramen de la lámina cribosa

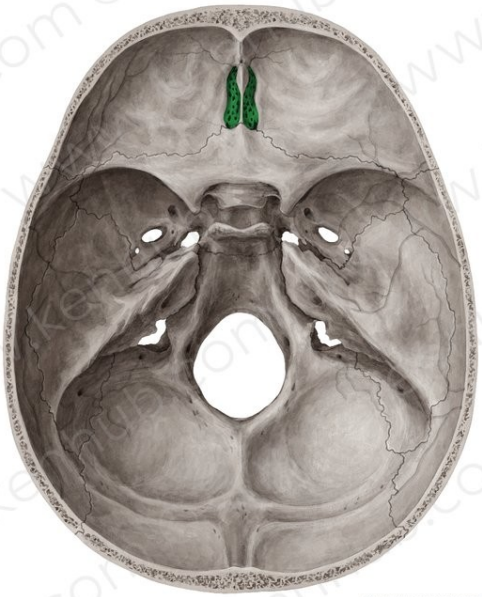

Lamina cribosa del hueso etmoides

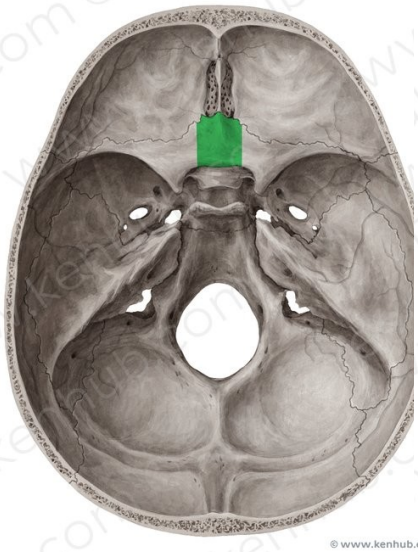

Yugo esfemoidal

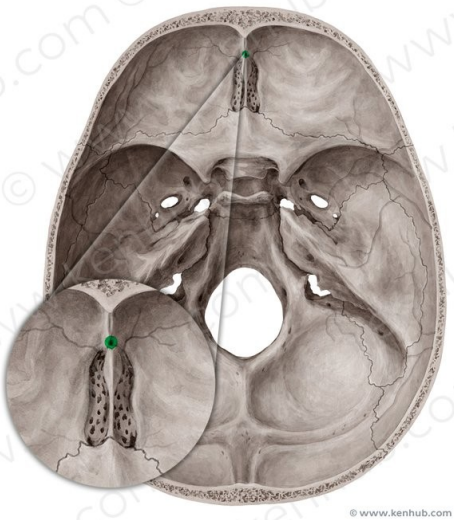

Foramen ciego

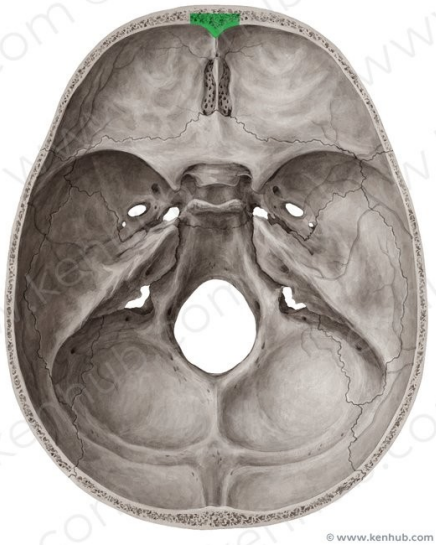

Cresta frontal

Fosa craneal media

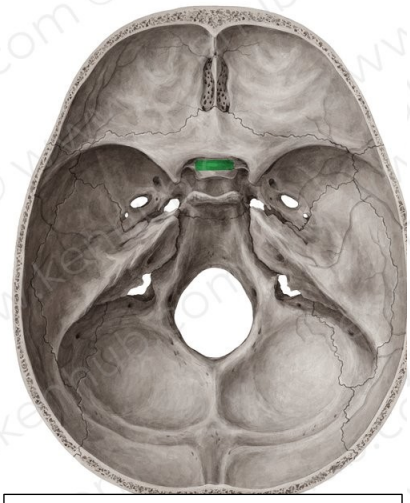

Surco prequiasmatico

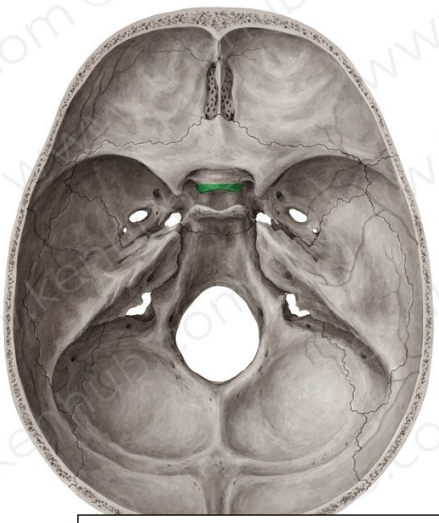

Tubérculo de la silla del hueso esfenoides

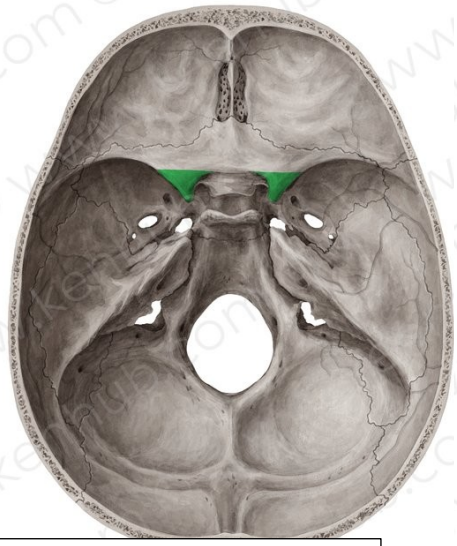

Procesos clinoides anterior del hueso

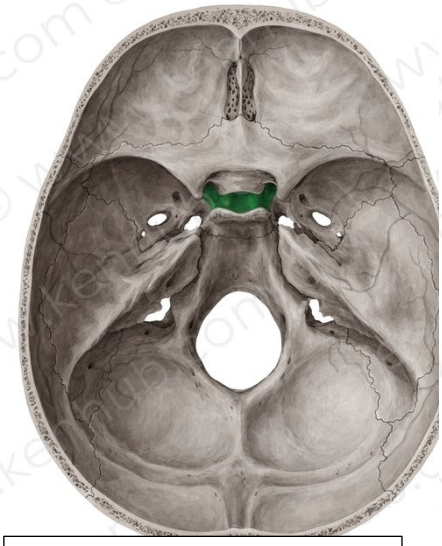

Silla turca del hueso esfenoides

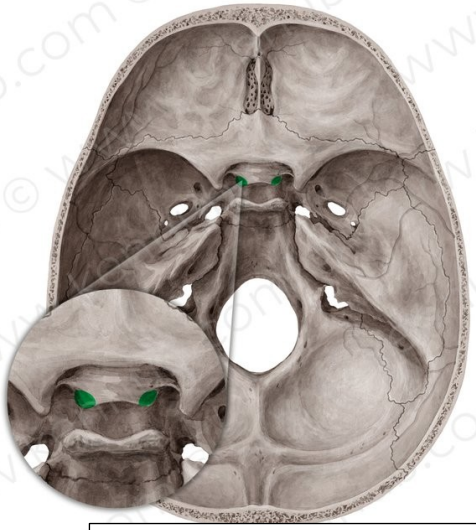

Procesos clinoides

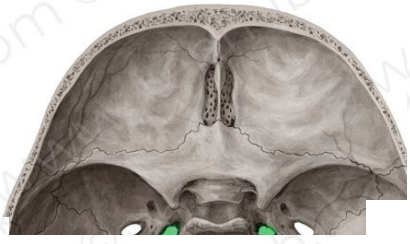

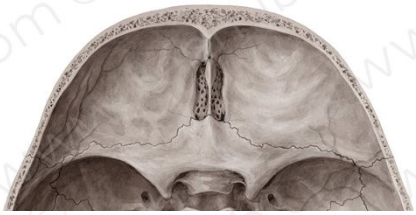

Surco carotideo del hueso esfenoides

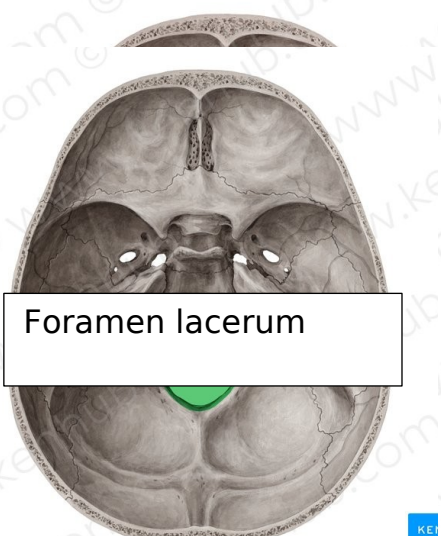

Foramen lacerum

Foramen espinoso del hueso esfenoides

Fisura orbitaria

Foramen redondo del hueso esfenoides

Foramen oval del hueso esfenoides

Impresión trigeminal del hueso temporal

Conducto carotideo del hueso temporal

Fosa craneal posterior

© www.kenhub.com

Hueso cigomático

Hueso maxilar

Mandíbula

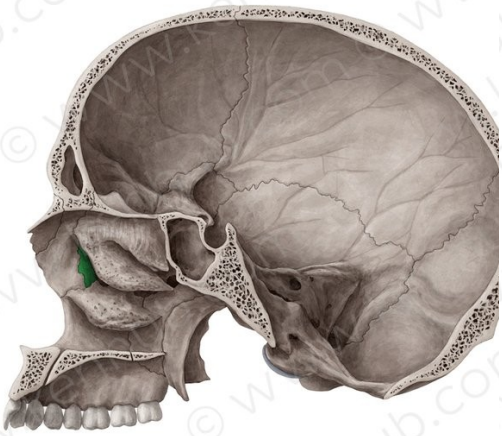

Hueso lagrimal

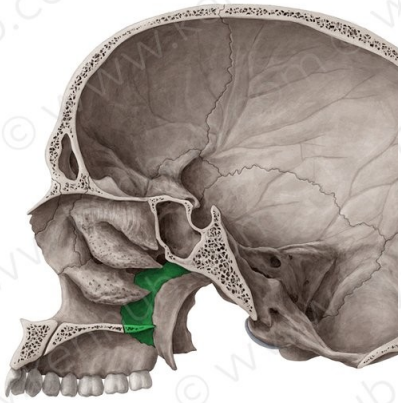

Hueso palatino

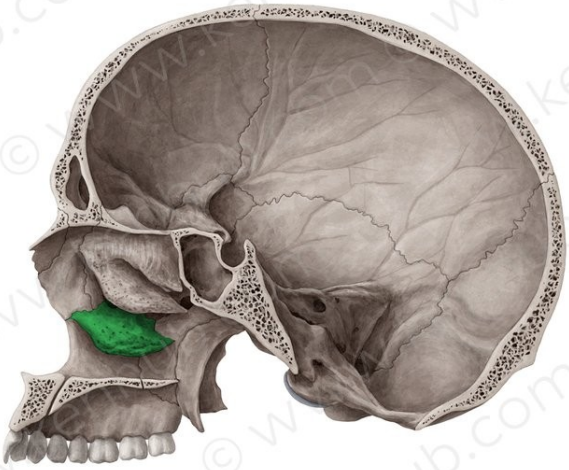

Cornete nasal inferior

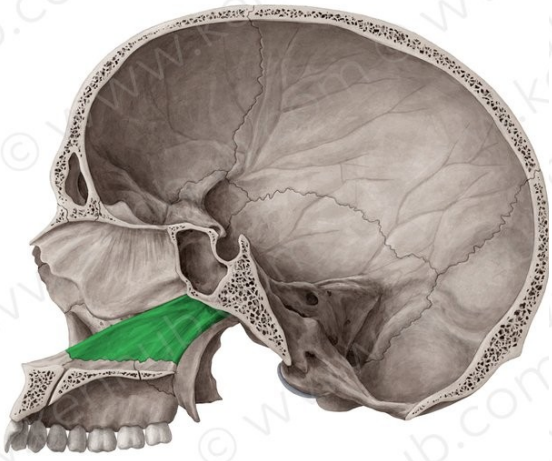

Vómer

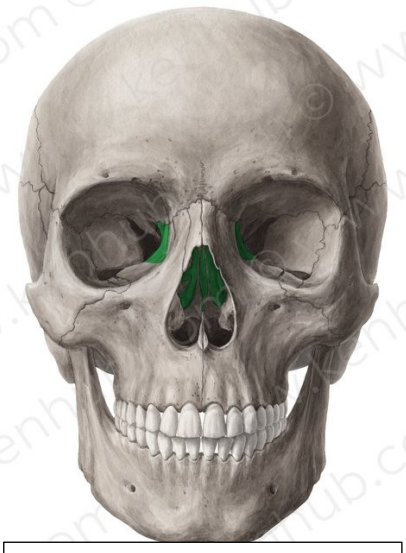

Hueso etmoides

Hueso esfenoides

Hueso parietal

Hueso temporal

Hueso parietal

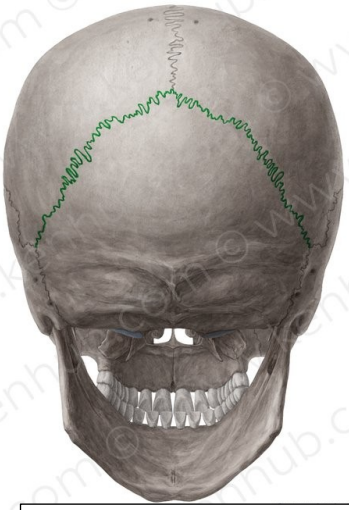

Sutura lambdoidea

Hueso occipital

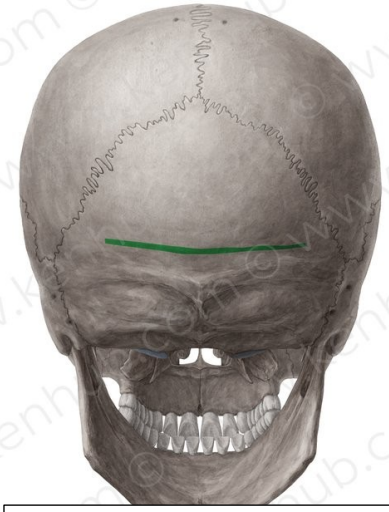

Línea nucal suprema del hueso occipital

Línea nucal superior del hueso occipital

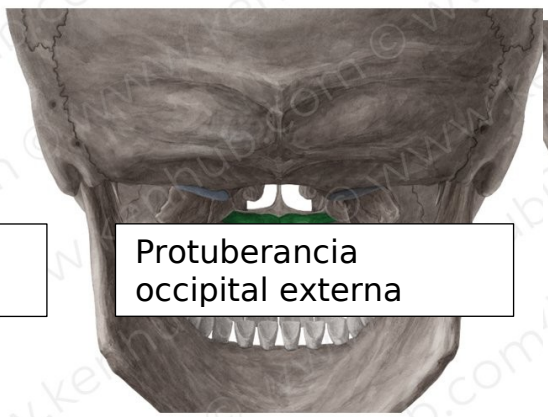

Protuberancia occipital externa

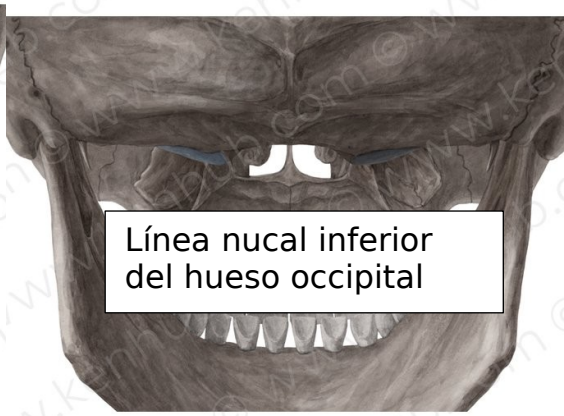

Línea nucal inferior del hueso occipital

Condilo occipital

Hueso palatino

Foramen incisivo del hueso maxilar

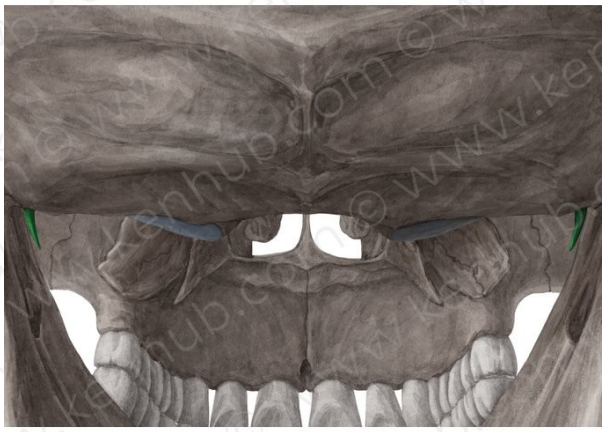

Proceso palatino del hueso maxilar

Proceso pterigoides del hueso esfenoides

Proceso estiloides del hueso temporal

Proceso mastoides del hueso temporal

Foramen mastoideo del hueso temporal

Foramen mandibular

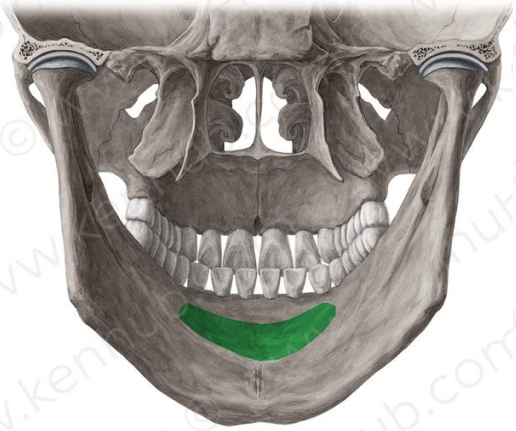

Fosa sublingual de la mandibula

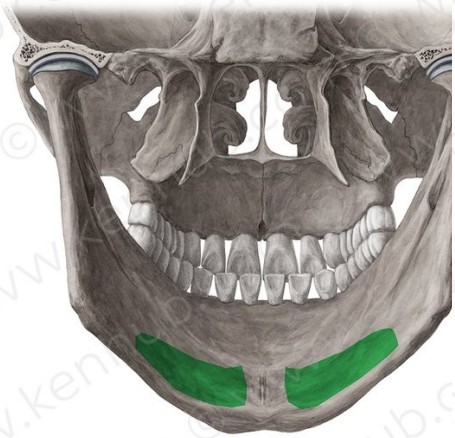

Fosita submandibular de la mandibula

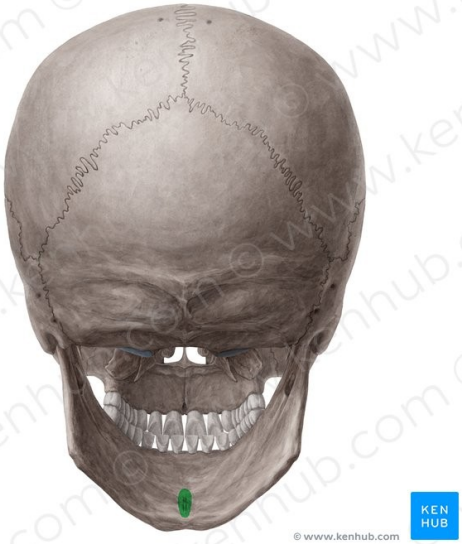

Espinas mentonianas de la mandibula

Hueso temporal

Porción petrosa del hueso temporal

Porción escamosa del hueso temporal

Borde parietal del hueso temporal

Borde occipital del hueso temporal

Proceso mastoides del hueso temporal

Incisura mastoidea del hueso temporal

Proceso estiloides del hueso temporal

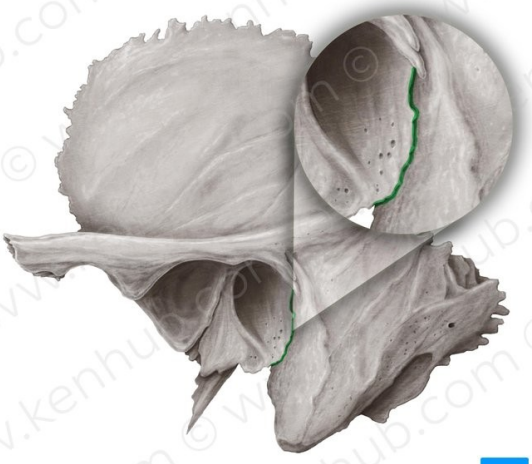

Fisura timpanomastoidea

Porción timpánica del hueso temporal

Orificio auditivo externo

Fisura petrotimpanica

Fisura timpanoescamosa

Fosa mandibular del hueso temporal

Tubérculo articular del hueso temporal

Hueso temporal

Porción petrosa del hueso temporal

Porción escamosa del hueso temporal

Borde parietal del hueso temporal

Borde esfenoidal del hueso temporal

Eminencia arcuata del

Surco para la arteria meníngea media del hueso temporal

Fosa subarcuata del hueso temporal

Fisura petroescamosa

Orificio auditivo

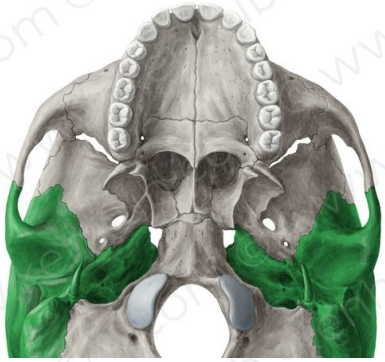

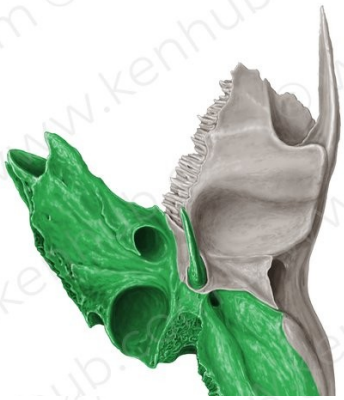

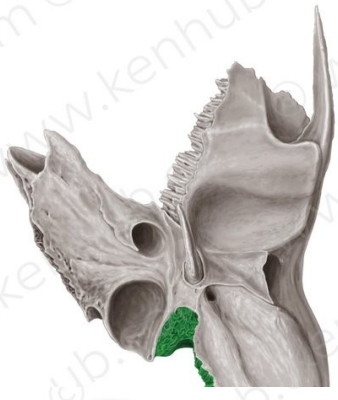

Hueso temporal

Porción petrosa del hueso temporal

Borde occipital de hueso temporal

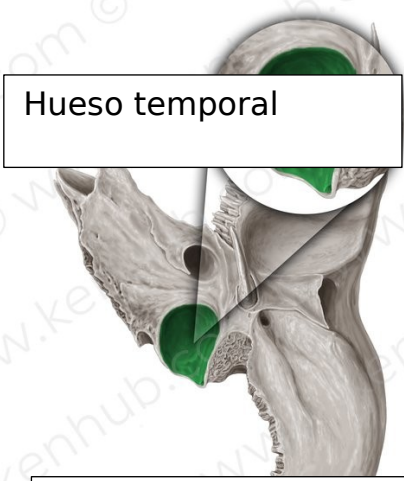

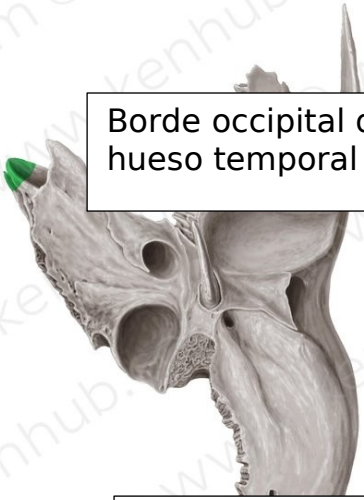

Proceso mastoides del hueso temporal

Incisura mastoidea del hueso temporal

Foramen mastoideo del hueso temporal

© www.kenhub.com

Borde esfenoidal del hueso temporal

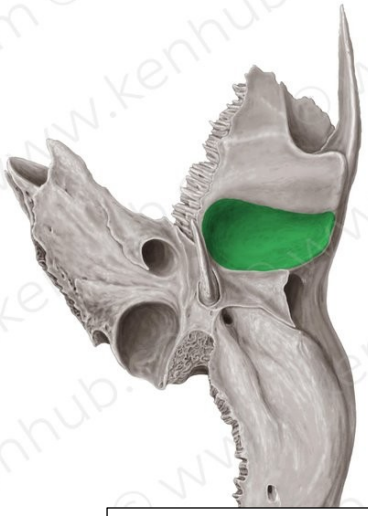

Fosa mandibular del hueso temporal

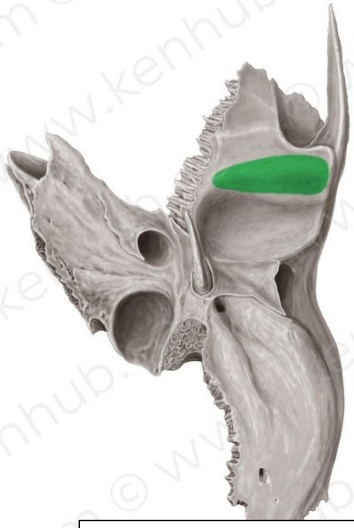

Tubérculo articular del hueso temporal

Proceso cigomático del hueso temporal

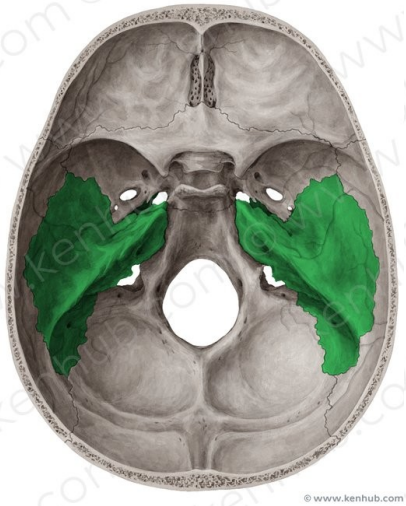

Hueso temporal

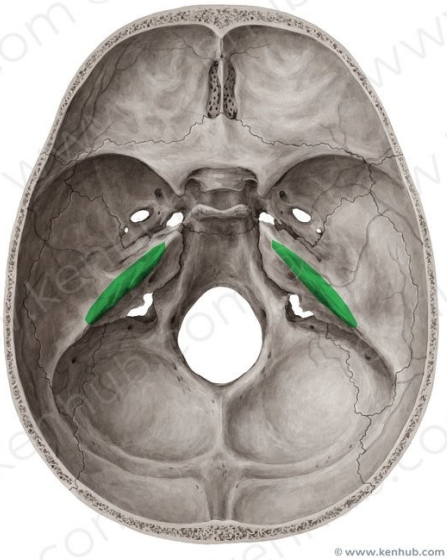

Eminencia arcuata del hueso temporal

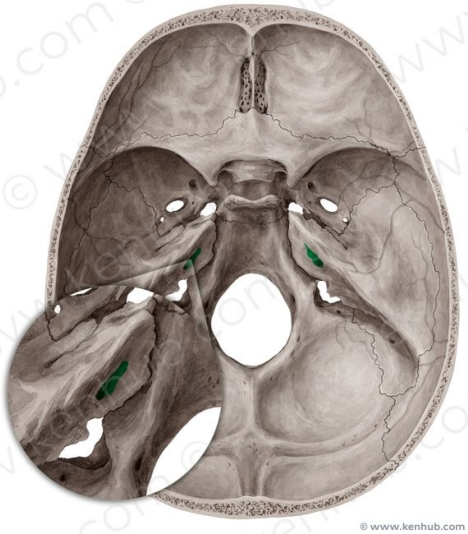

Conducto auditivo interno

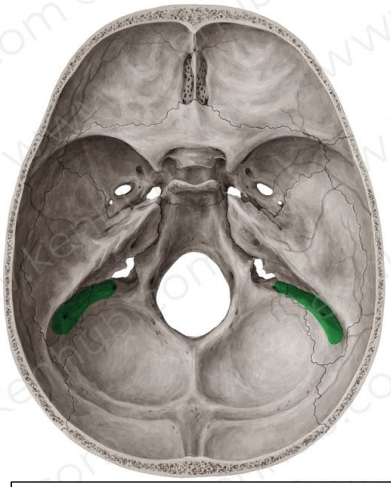

Surco del seno sigmoideo

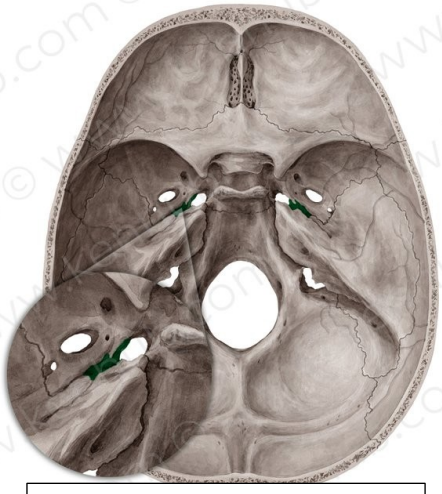

Conducto carotideo del hueso temporal

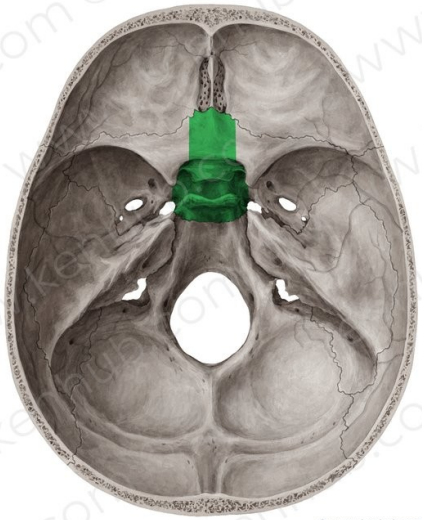

Cuerpo del hueso esfenoides

Cuerpo del hueso esfenoides

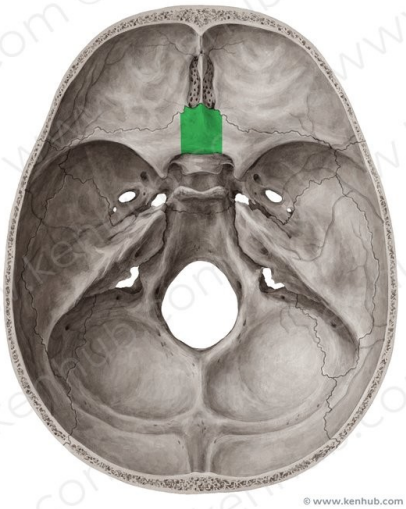

Yugo esfenoidal

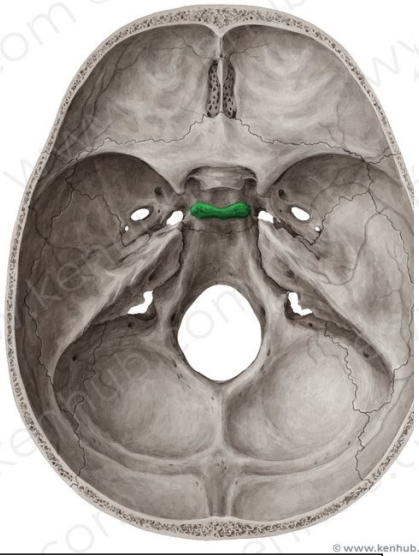

Dorso de la silla del hueso esfenoides

Dorso de la silla del hueso esfenoides

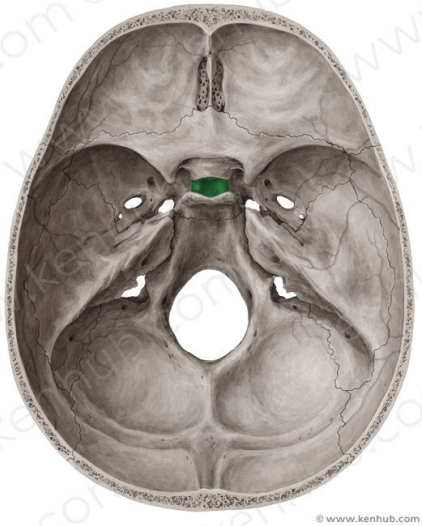

Fosa hipofisaria del hueso esfenoides

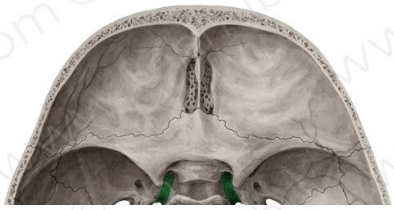

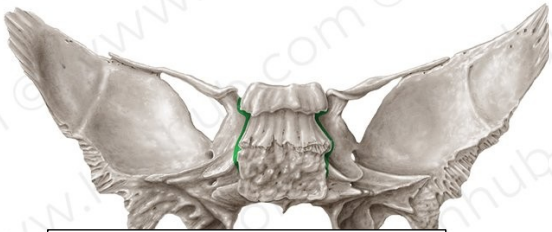

Procesos clinoides posterior del hueso

Procesos clinoides posterior del hueso

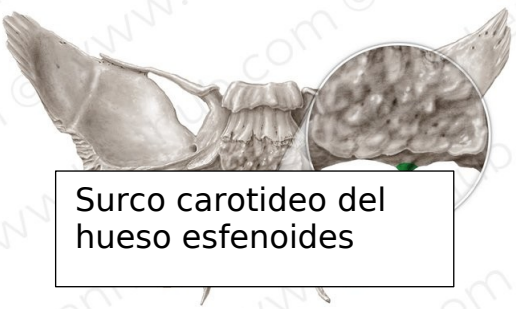

Surco carotideo del hueso esfenoides

Surco carotideo del hueso esfenoides

Cresta esfenoidal

Pico esfenoidal

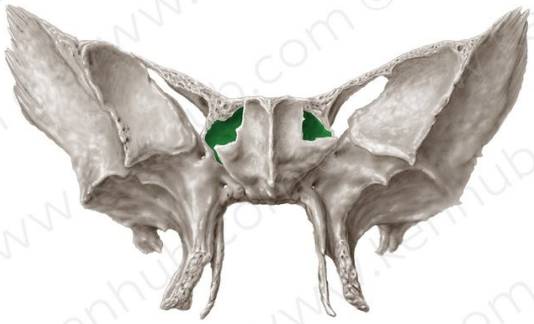

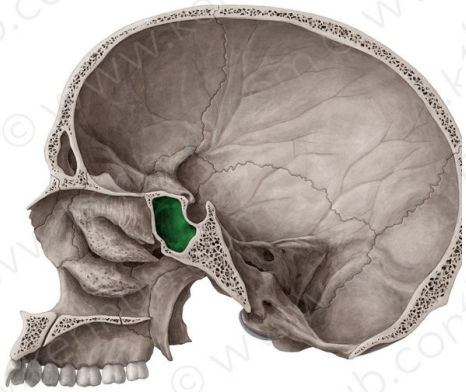

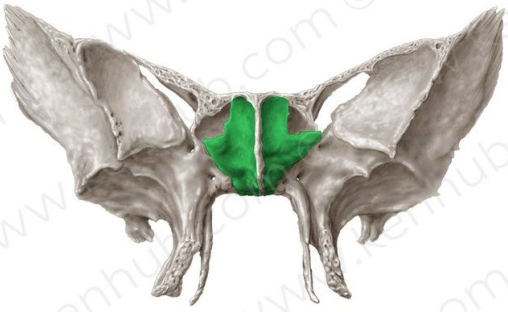

Seno esfenoidal

Seno esfenoidal

Cornete esfenoidal

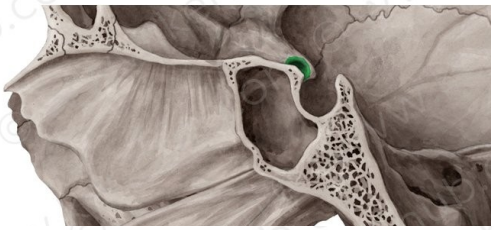

Ala menor del hueso esfenoides

Ala menor del hueso esfenoides

Conducto óptico del hueso esfenoides

© www.kenhub.com

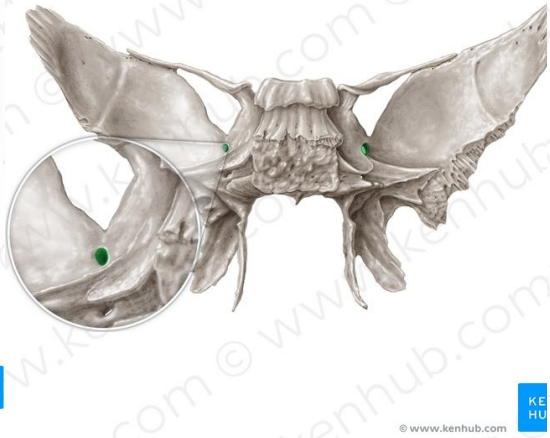

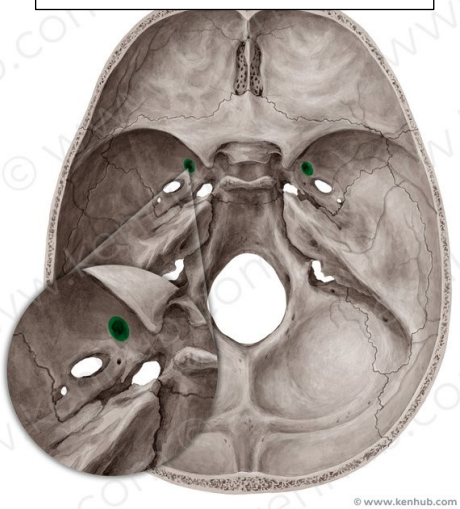

Cara orbitaria del ala mayor del hueso esfenoides

Foramen redondo del hueso esfenoides

Foramen redondo del hueso esfenoides

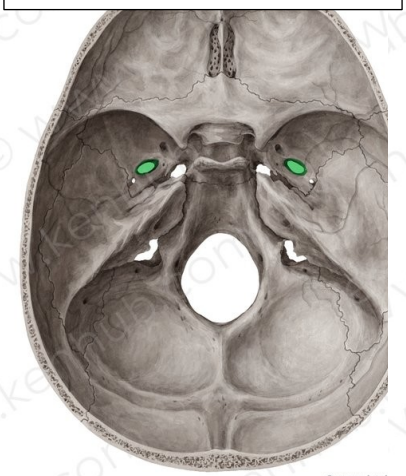

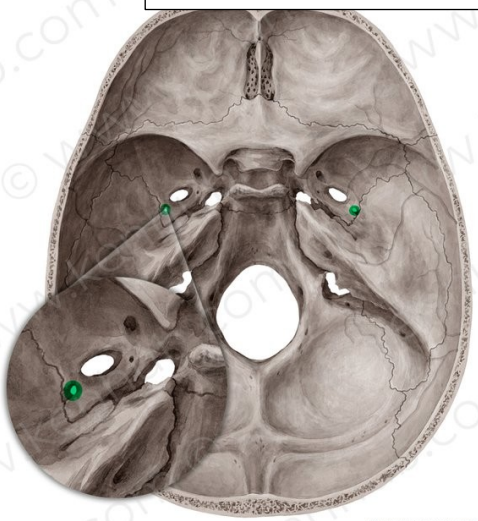

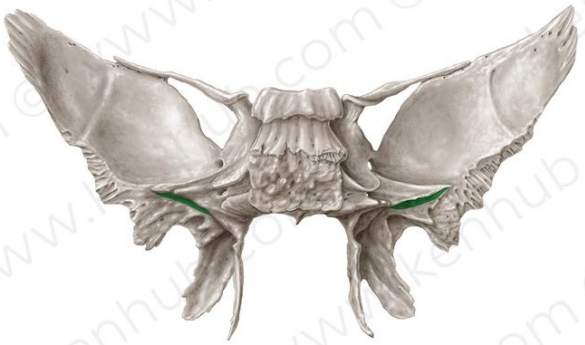

Foramen oval del hueso esfenoides

Foramen espinoso del hueso esfenoides

Surco de la tuba auditiva del hueso esfenoides

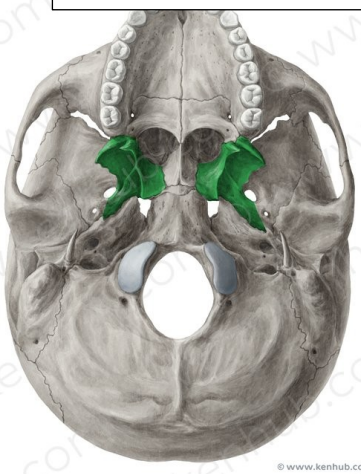

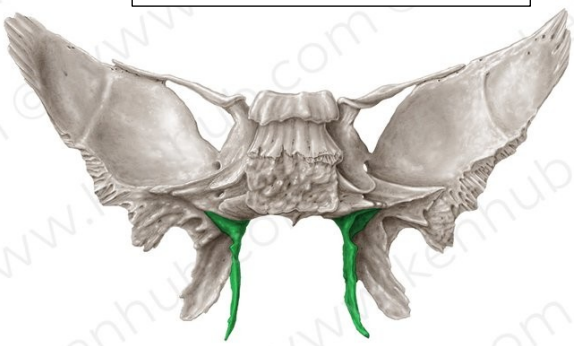

Proceso pterigoides del hueso esfenoides

Proceso pterigoides del hueso esfenoides

Lamina medial del proceso pterigoides del hueso esfenoides

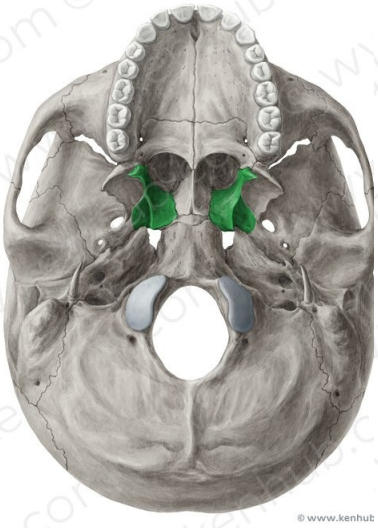

Lamina medial del proceso pterigoides del hueso esfenoides

Lamina lateral del proceso pterigoides del hueso esfenoides

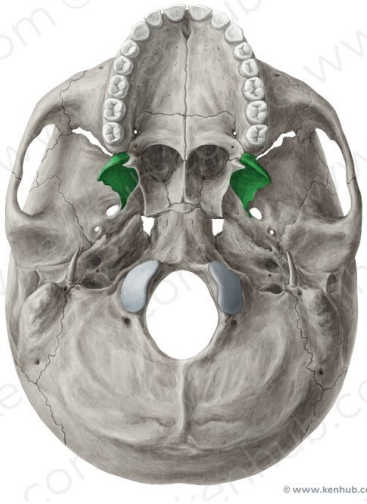

Lamina lateral del proceso pterigoides del hueso esfenoides

Celdillas etmoidales

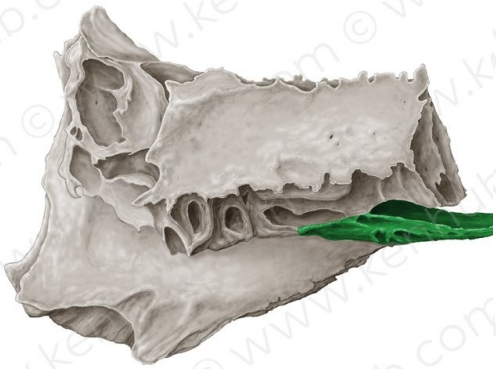

Cornete nasal medio del hueso etmoides

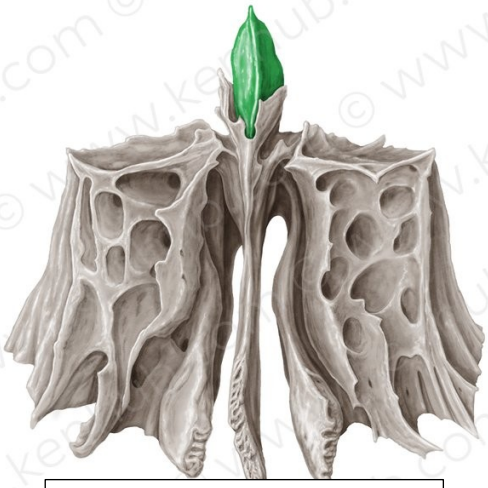

Crista galli del hueso etmoides

Lamina perpendicular del hueso etmoides

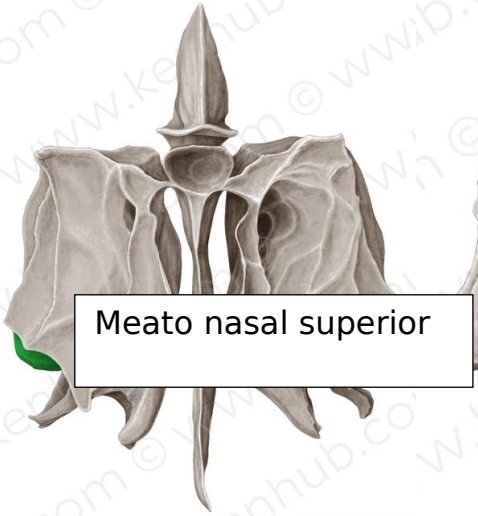

Meato nasal superior

Lamina orbitaria del hueso etmoides

Lamina cribosa del hueso etmoides

Bulla etmoidal

Celdillas etmoidales

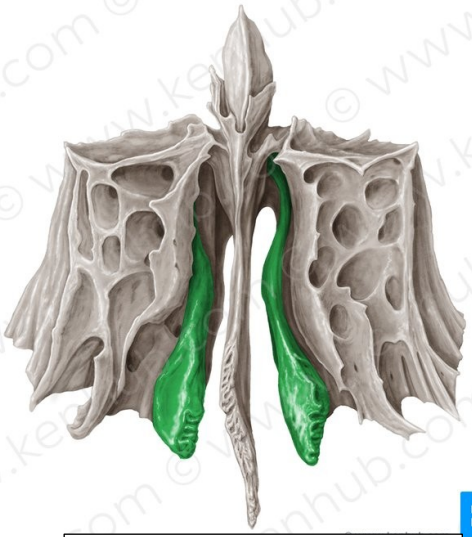

Cornete nasal medio del hueso etmoides

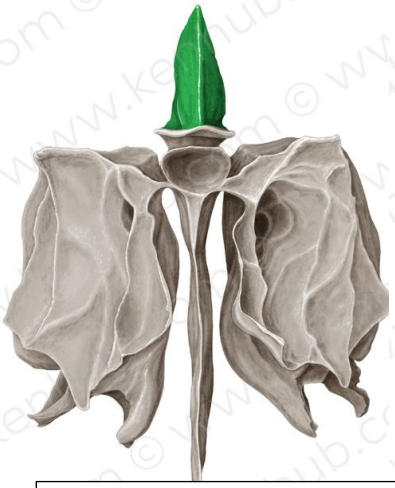

Crista galli del hueso etmoides

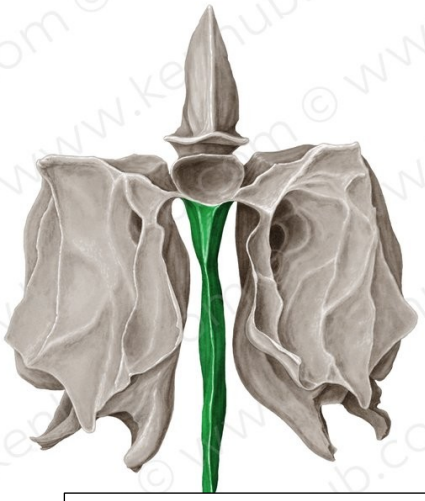

Lamina perpendicular del hueso etmoides

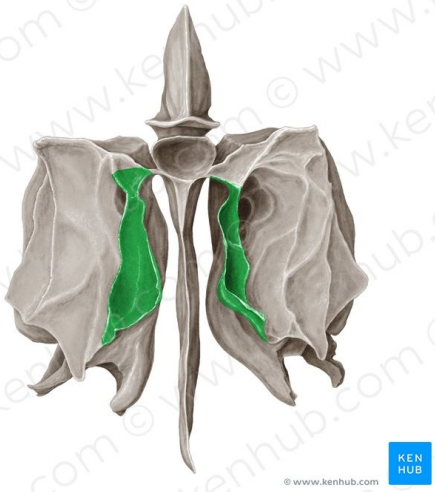

Cornete nasal superior del hueso etmoides

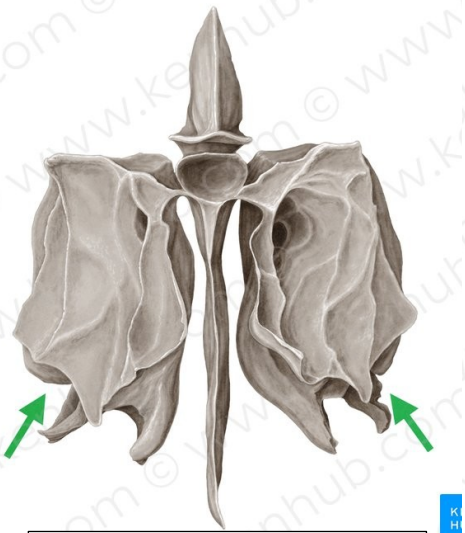

Infundíbulo etmoidal

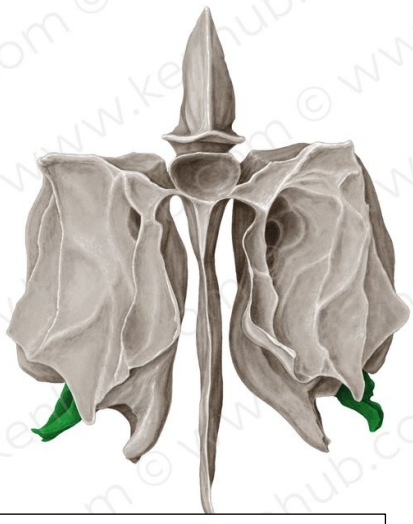

Proceso unciforme del hueso etmoides

Hueso frontal

Hueso parietal

Hueso occipital

Sutura coronal

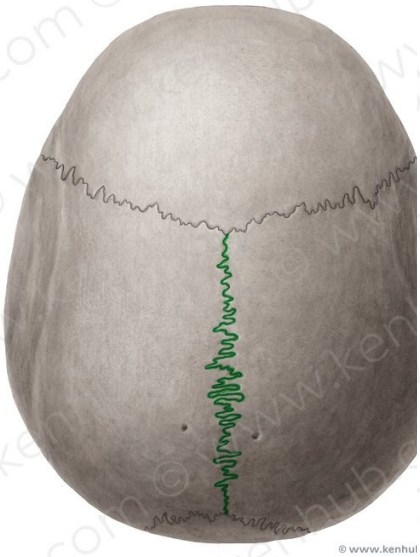

Sutura sagital

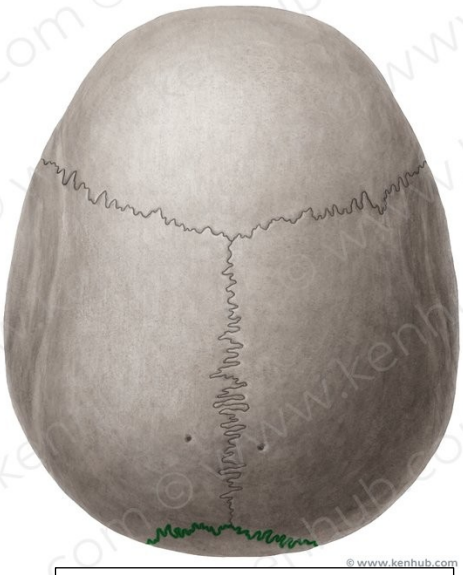

Sutura lambdoidea

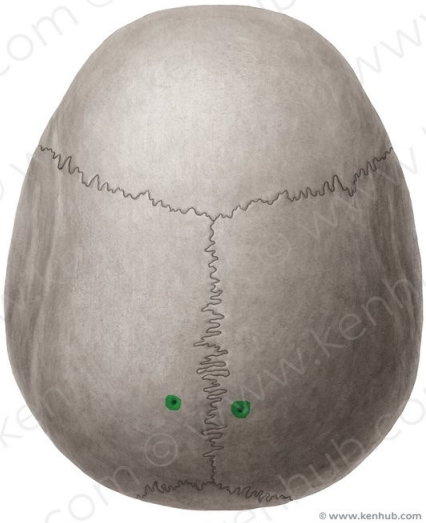

Foramen parietal

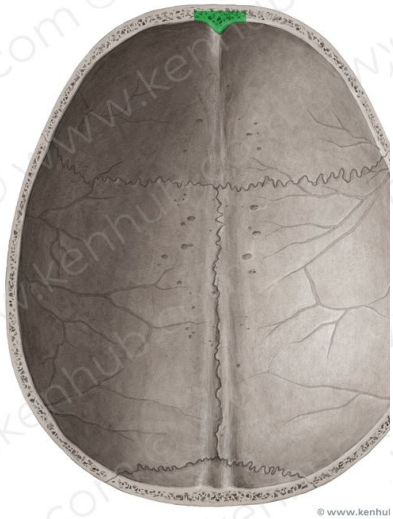

Cresta frontal

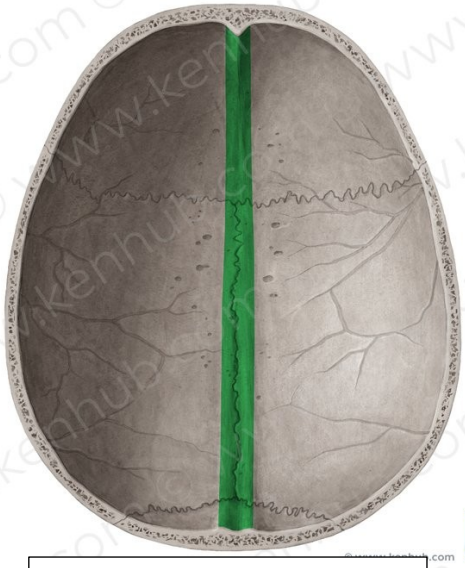

Surco del seno sagital superior

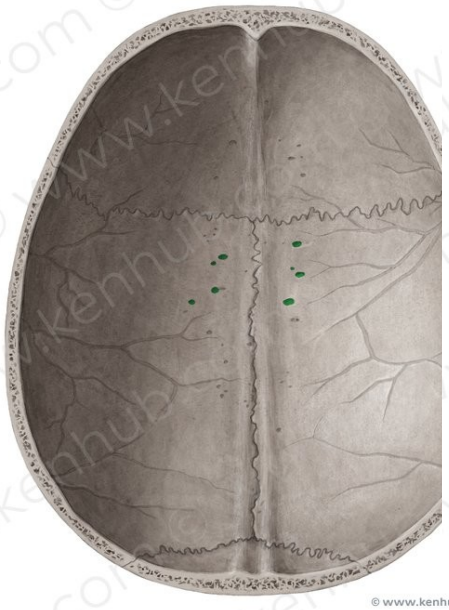

Fositas granulares

Surcos arteriales

Diploe

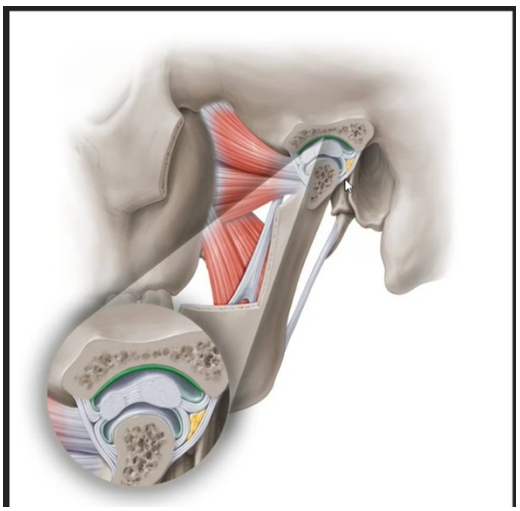

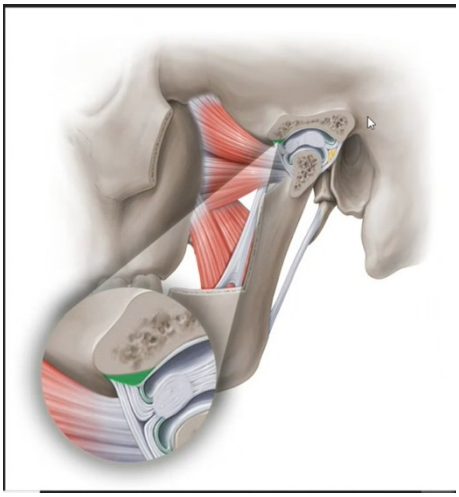

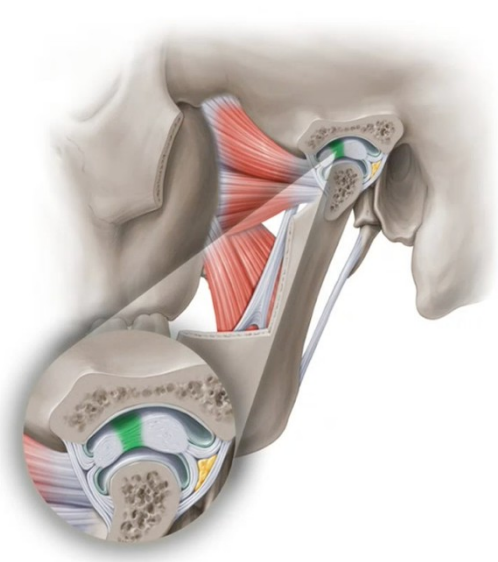

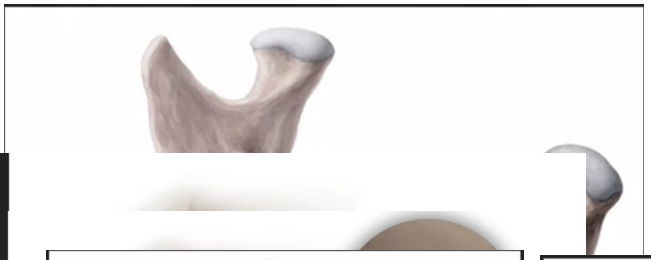

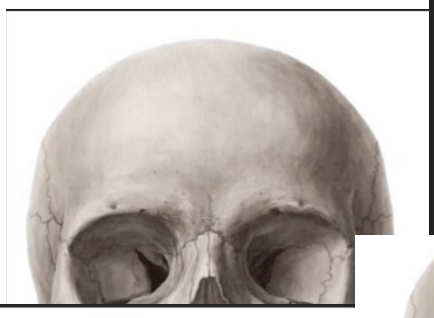

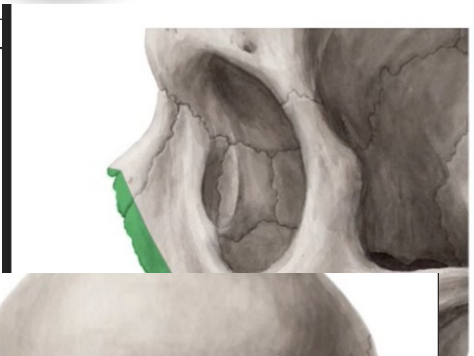

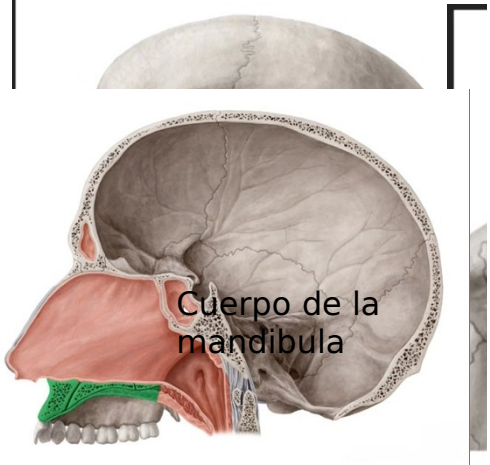

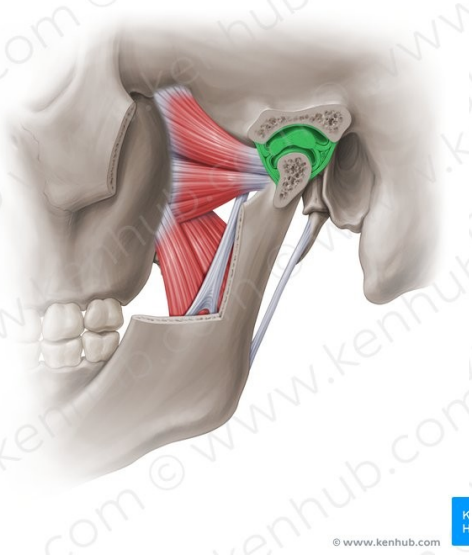

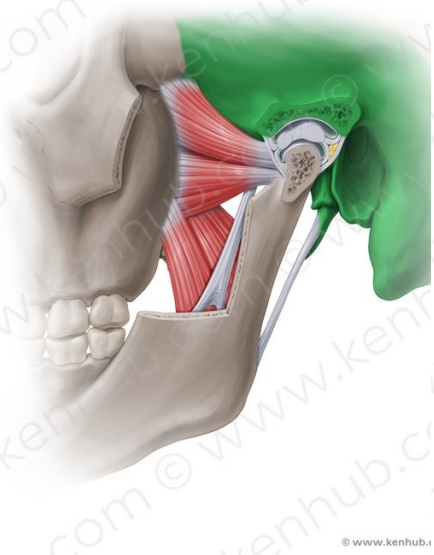

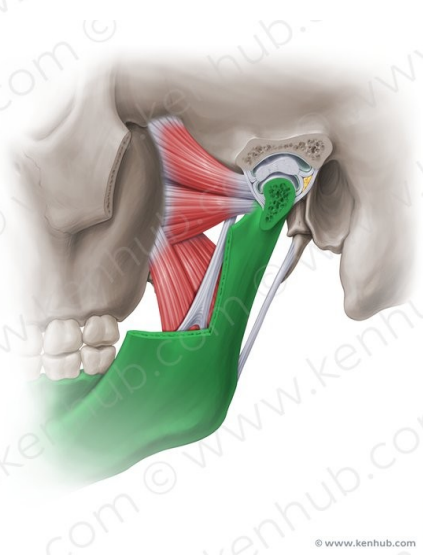

Articulación temporomandibular

Hueso temporal

Mandibula

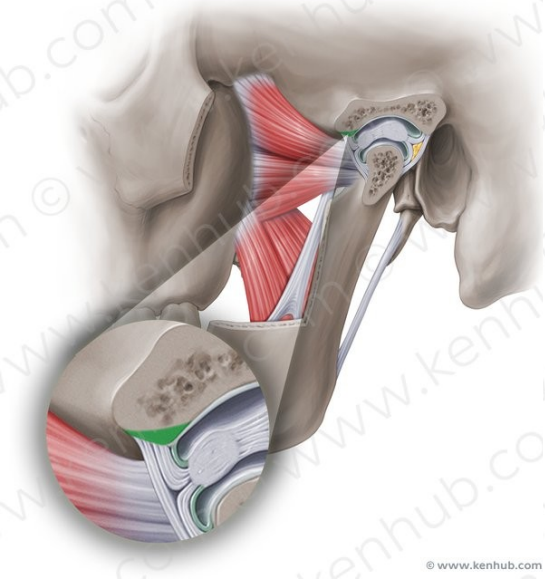

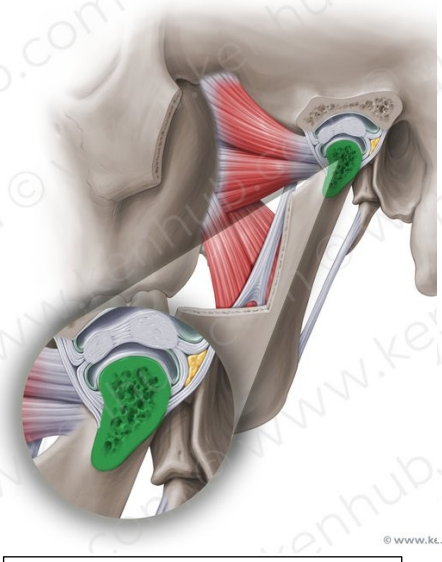

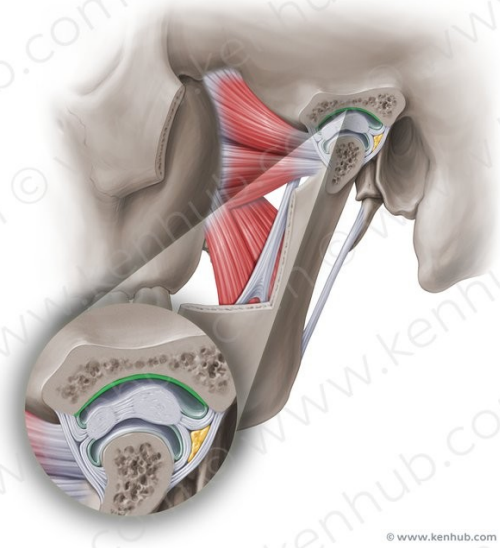

Tubérculo articular del hueso temporal

Proceso condilar de la mandibula

Superficie articular de la fosa mandibular del hueso temporal

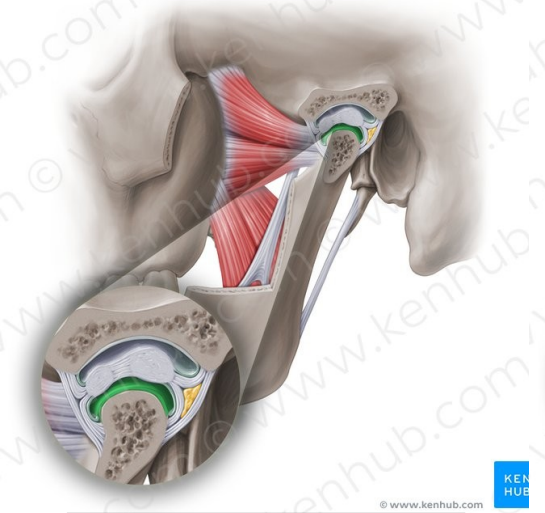

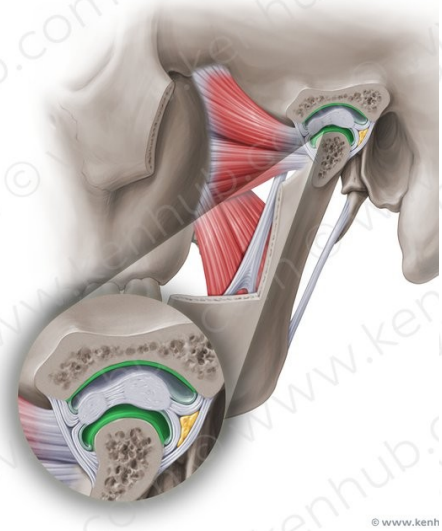

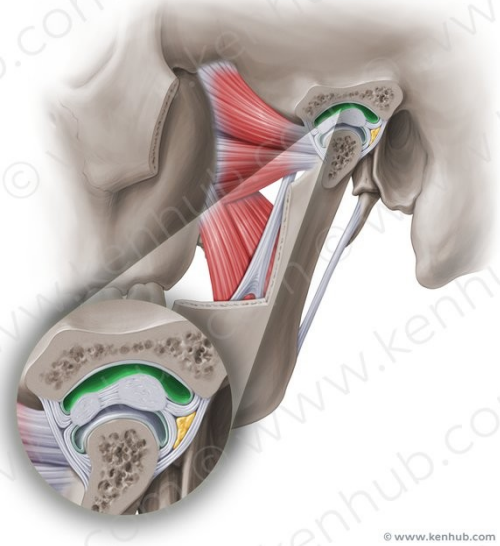

Superficie articular del condilo mandibular

Cartílago articular de la articulación temporomandibular

Cavidad superior de la articulación temporomandibular

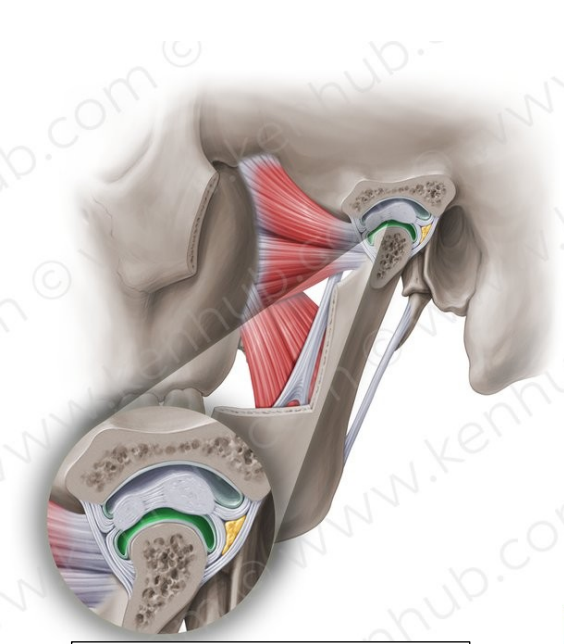

Cavidad inferior de la articulación temporomandibular

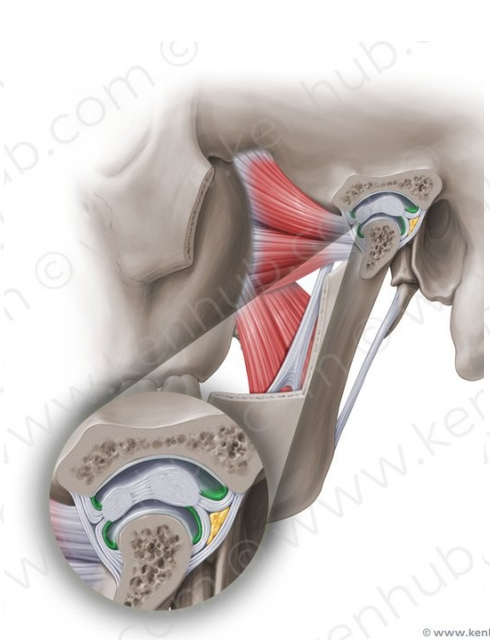

Membrana sinovial de la articulación temporomandibular

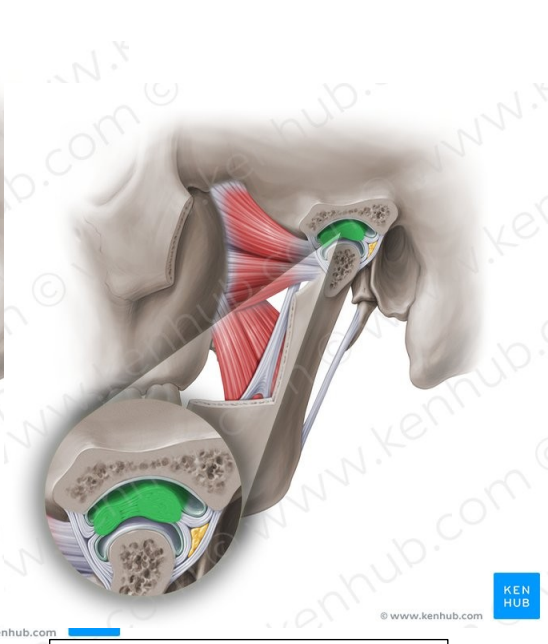

Disco articular de la articulación temporomandibular

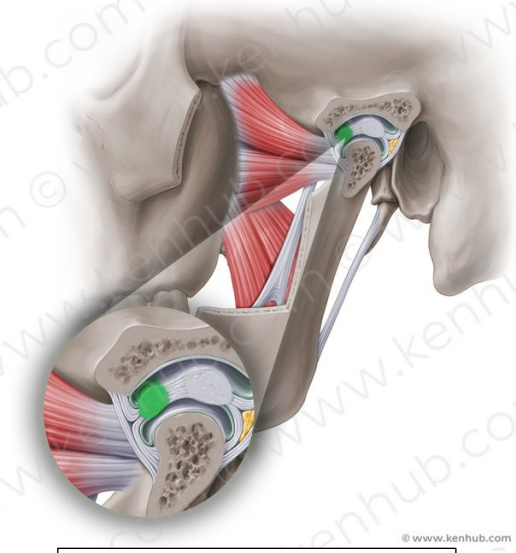

Engrosamiento anterior del disco articular de la articulación

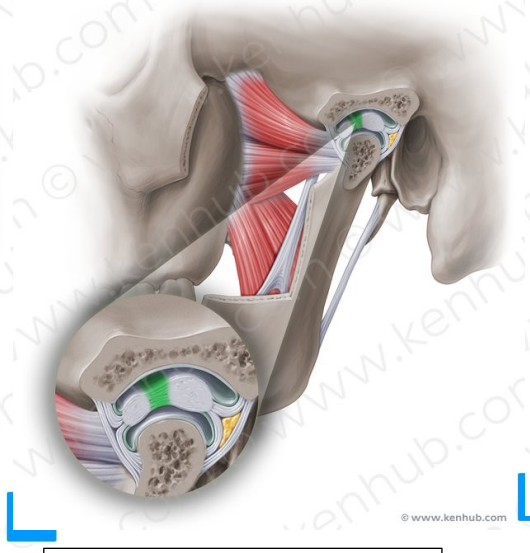

Zona intermedia del disco articular de la articulación

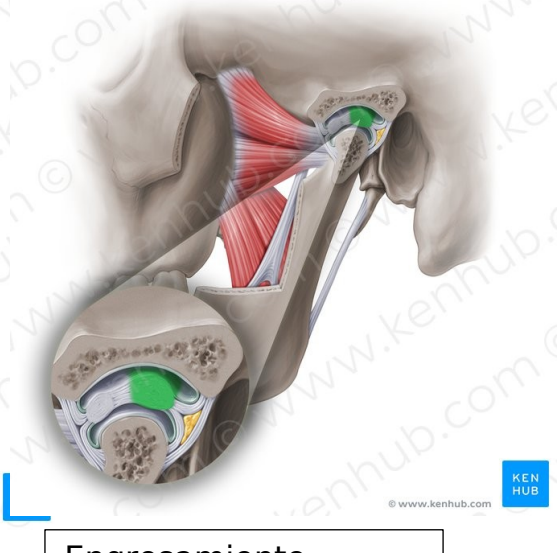

Engrosamiento posterior del disco articular de la articulación

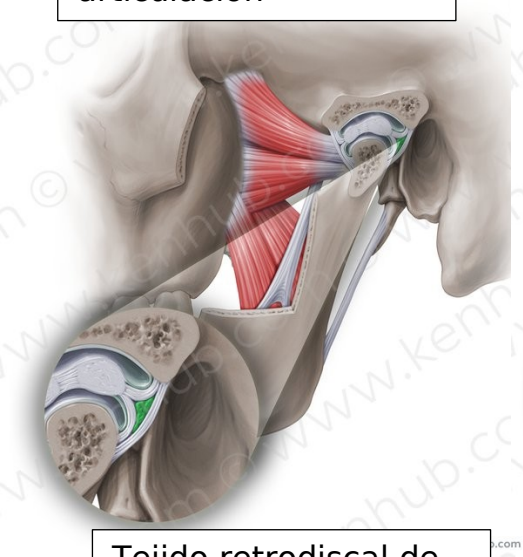

Tejido retrodiscal de la articulación temporomandibular

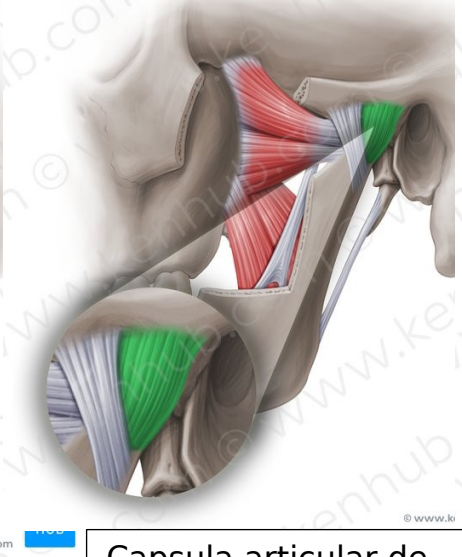

Capsula articular de la articulación temporomandibular

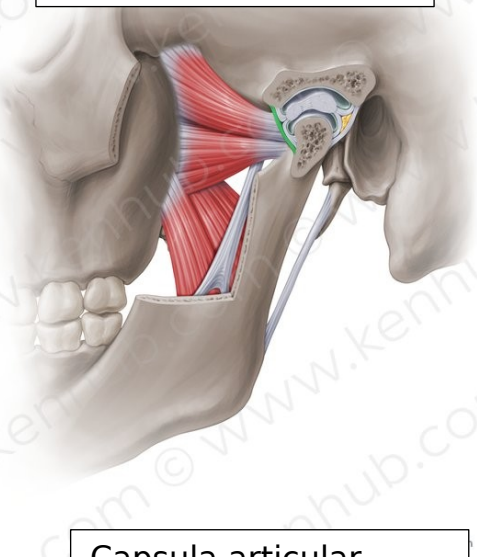

Capsula articular anterior de la articulación temporomandibular

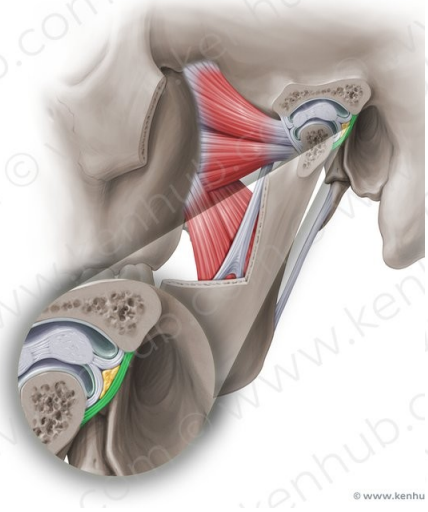

Capsula articular posterior de la articulación

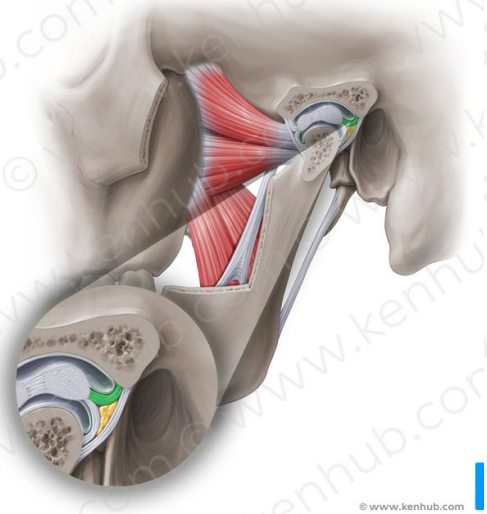

Inserción temporal posterior del disco articular de la articulación

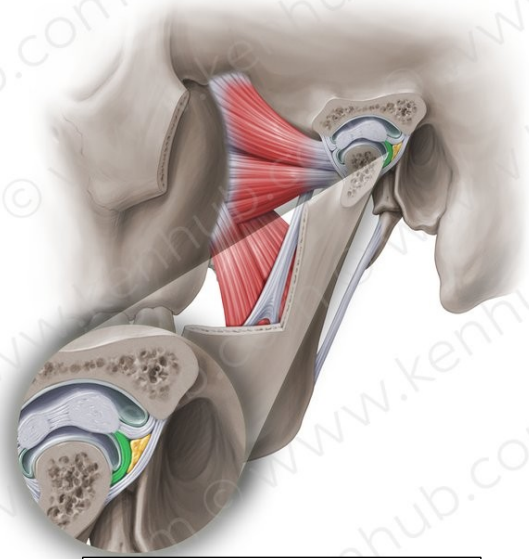

Inserción mandibular posterior del disco articular de la articulación

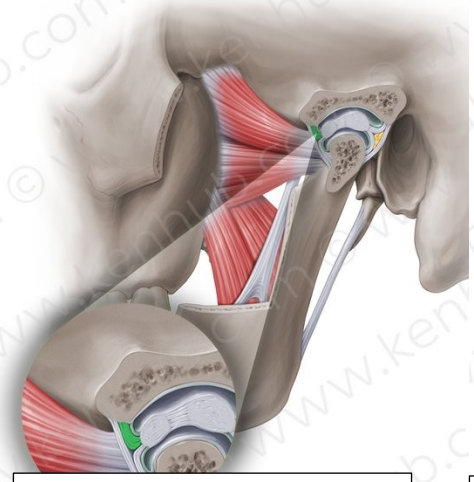

Inserción temporal anterior del disco articular de la articulación

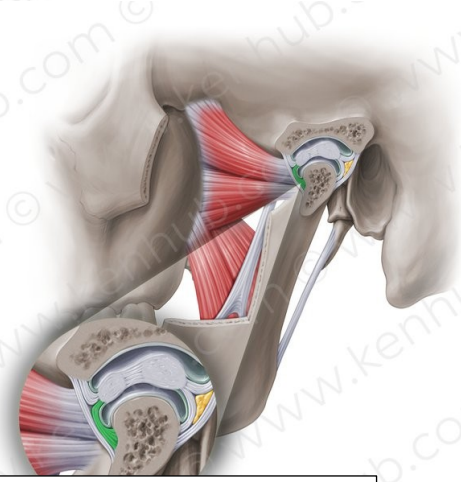

Inserción mandibular anterior del disco articular de la articulación

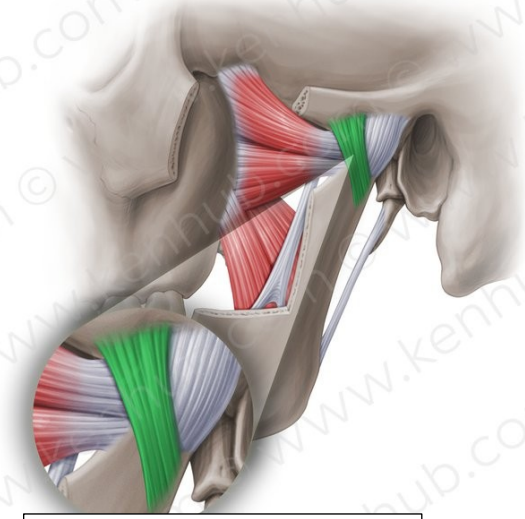

Ligamento lateral de la articulación temporomandibular

Conducto auditivo externo del hueso temporal

Proceso mastoides del hueso temporal

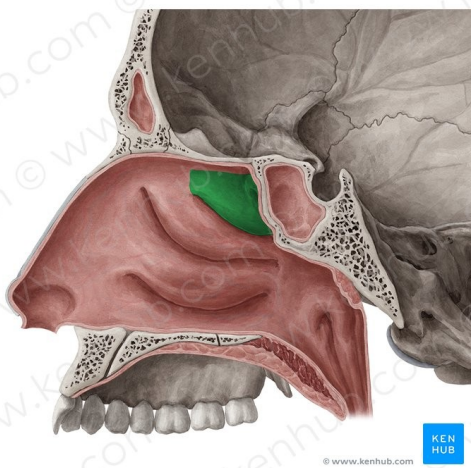

Cara nasal del maxilar

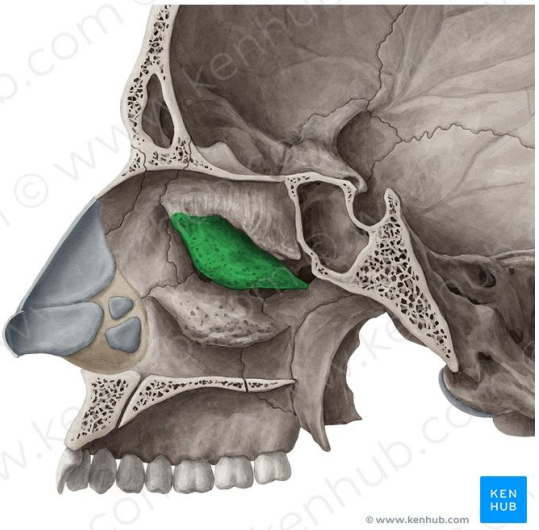

Lamina medial del proceso pterigoides del hueso esfenoides

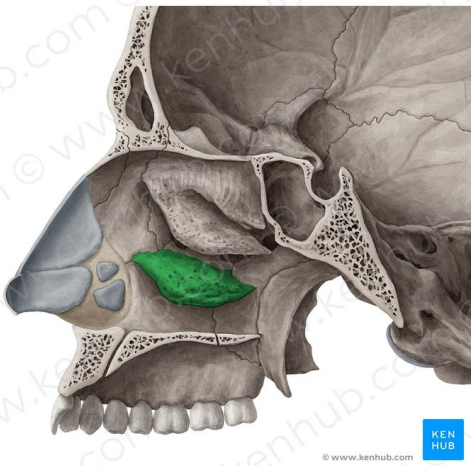

Cornete nasal superior del hueso

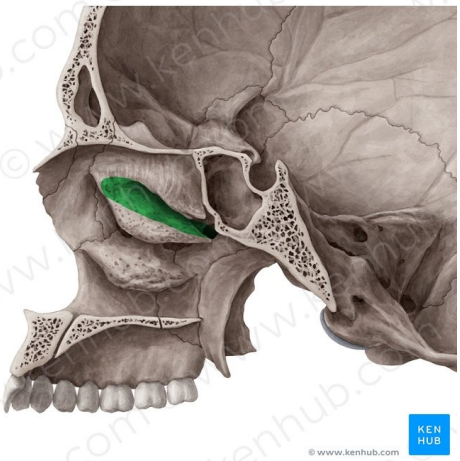

Cornete nasal medio del hueso etmoides

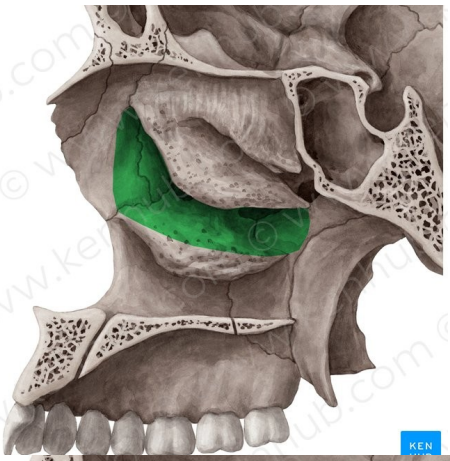

Cornete nasal inferior

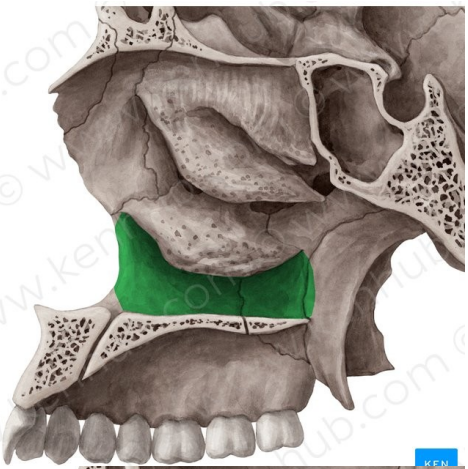

Meato nasal superior

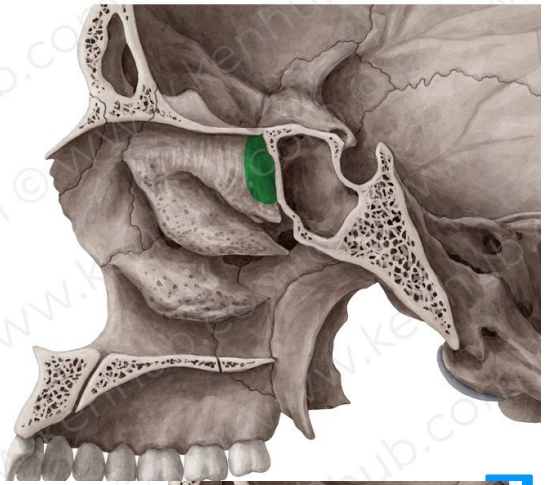

Meato nasal medio

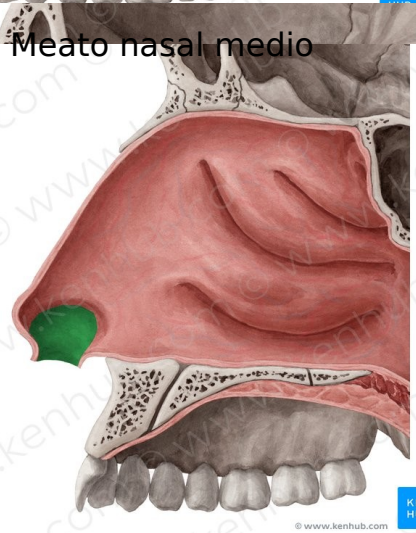

Meato nasal inferior

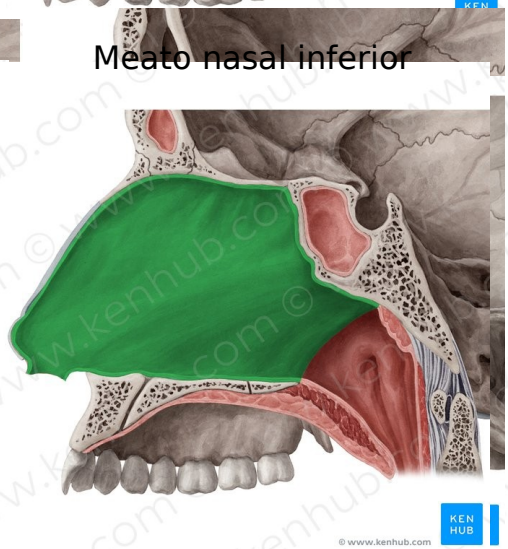

Receso esfenoetmoidal

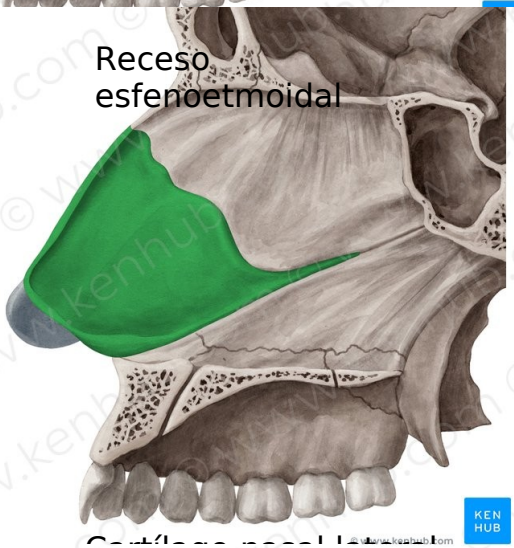

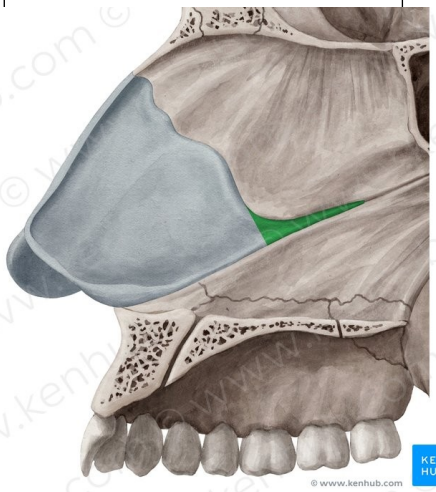

Proceso posterior del cartílago del tabique nasal

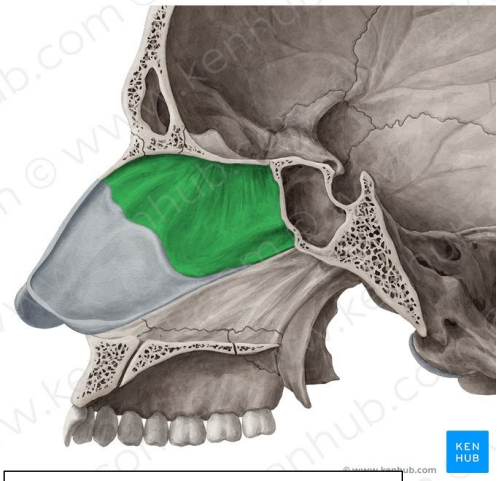

Lamina perpendicular del hueso etmoides

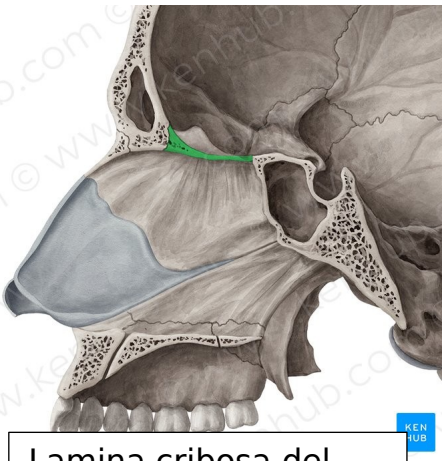

Lamina cribosa del hueso etmoides

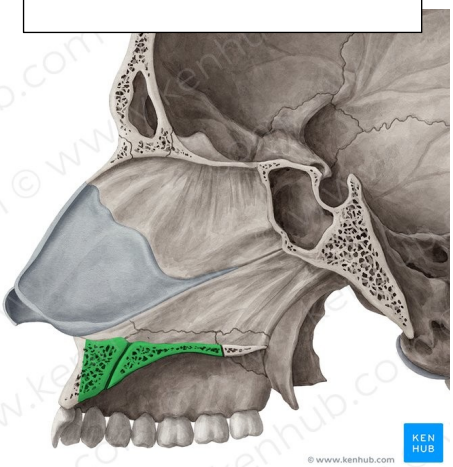

Proceso palatino del hueso maxilar

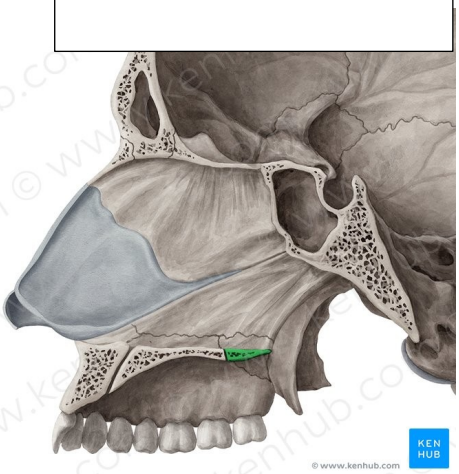

Lamina horizontal del hueso palatino

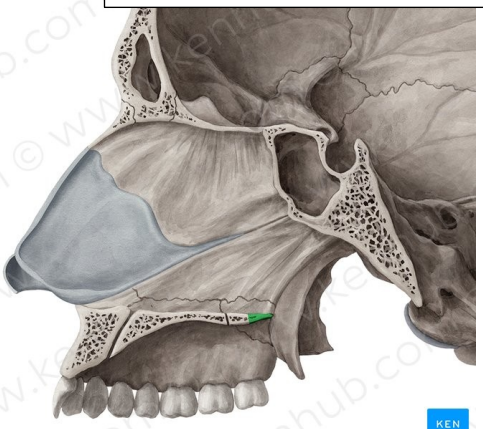

Espina nasal posterior del hueso palatino

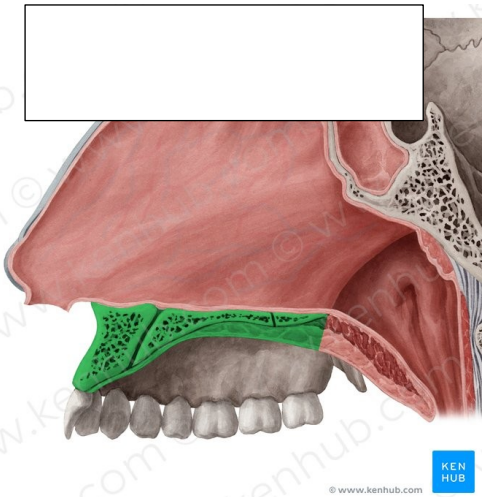

Paladar duro

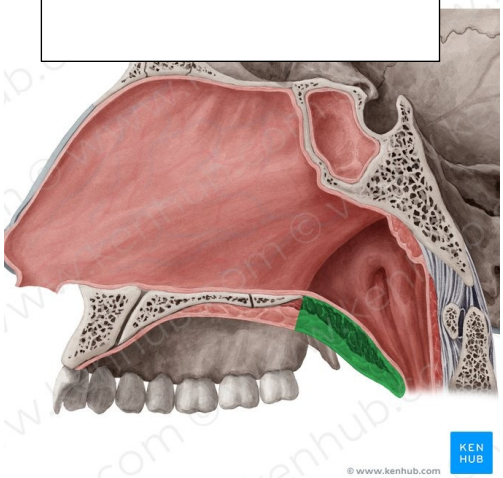

Paladar blando

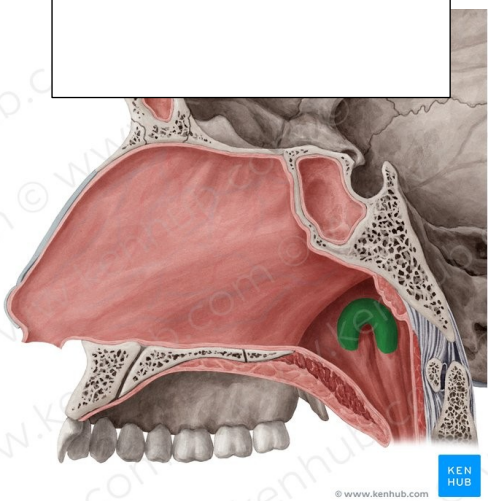

Torus tubárico

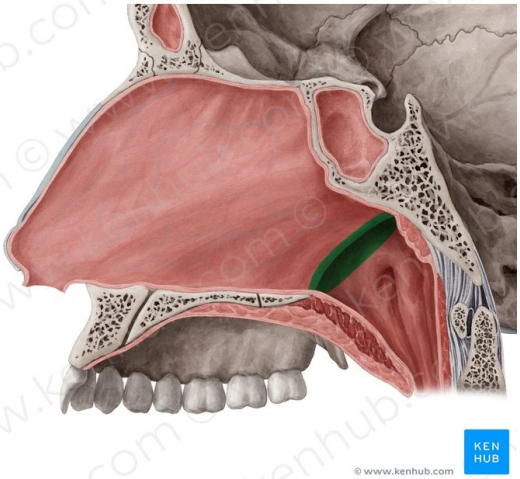

Coanas

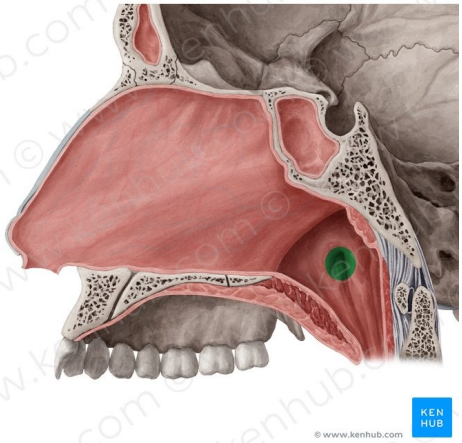

Orificio faringe de la tuba auditiva

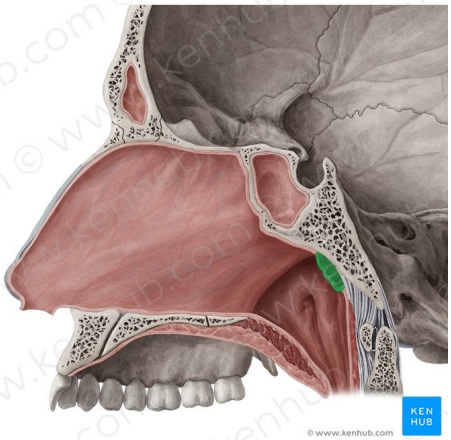

Tonsila faringe

Hueso frontal

Foramen supraorbitario del hueso temporal

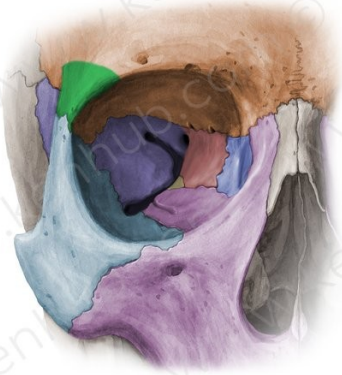

Proceso cigomático del hueso frontal

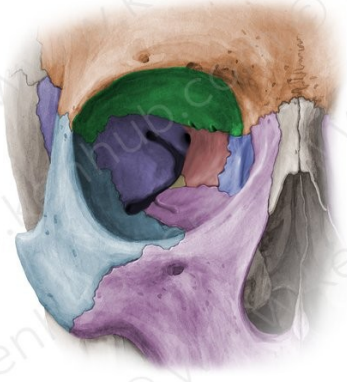

Cara orbitaria del hueso frontal

Forámenes etmoidales anteriores y posteriores

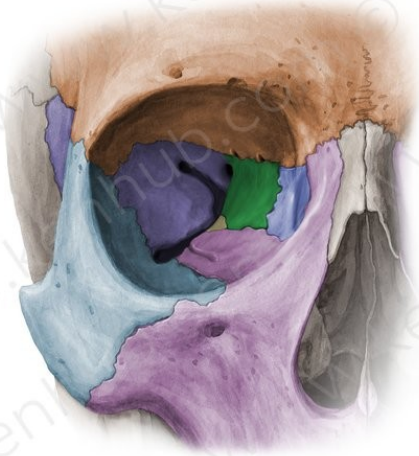

Lamina orbitaria del hueso etmoides

Proceso orbitario del hueso palatino

Hueso lagrimal

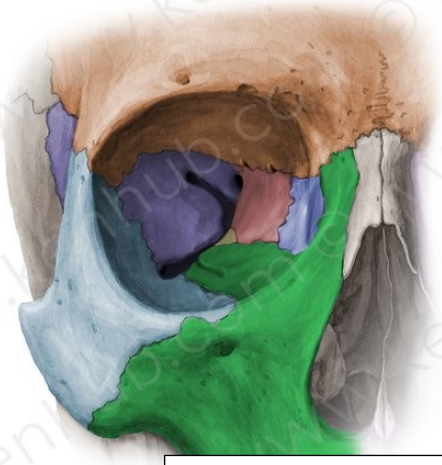

Hueso maxilar

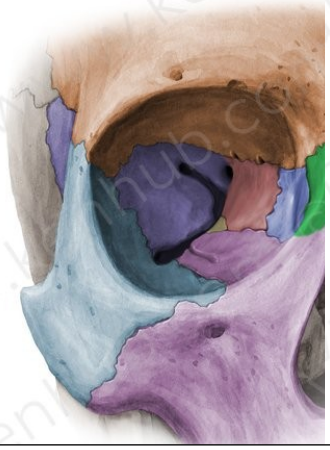

Proceso frontal del maxilar

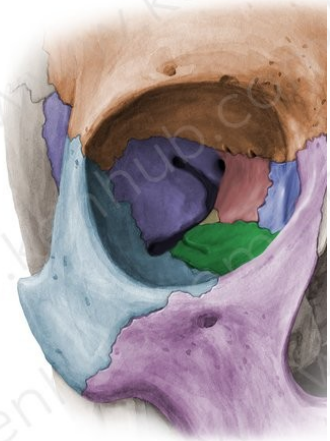

Cara orbitaria del maxilar

Surco infraorbitario

Foramen infraorbitario del hueso maxilar

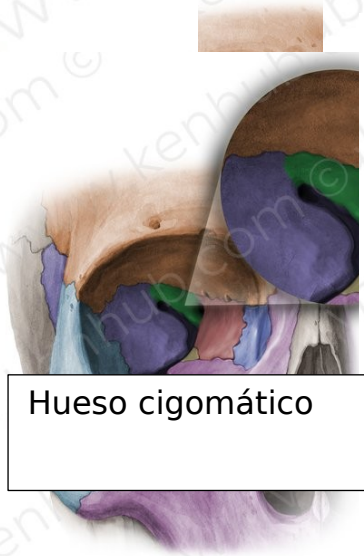

Hueso cigomático

Cara orbitaria del hueso cigomático

© www.kenhub.com

Ala mayor del hueso esfenoides

Ala menor del hueso esfenoides

Conducto óptico del hueso esfenoides

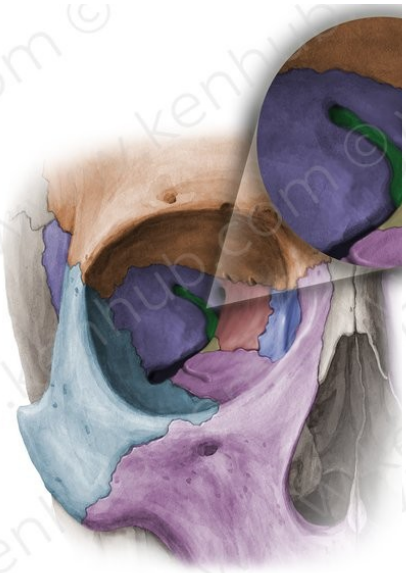

Fisura orbitaria superior

Fisura orbitaria inferior

© www.kenhub.com

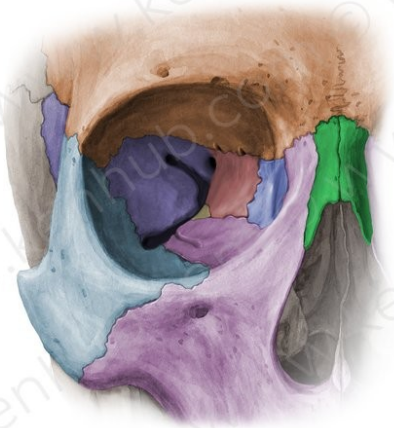

Hueso nasal